

CASE REPORT

DOI: 10.5336/caserep.2025-109953

Trichoblastoma on the Eyelid: So What to Do Now?

^{id} Betül DERTSİZ KOZAN^a, ^{id} Mehtap SAVAR ÇAĞLAYAN^a, ^{id} Tuğçem BİÇAK^a

^aUniversity of Health Sciences Faculty of Medicine, Diyarbakır Gazi Yaşargil Training and Research Hospital, Department of Eye Diseases Diyarbakır, Türkiye

ABSTRACT TBL is considered benign and is very similar to and often confused with basal cell carcinoma. Only 6 cases have been reported in the periocular region, and this rare mass should be kept in mind because it can develop malignant transformation. An 81-year-old male patient had a lesion of approximately 25x10 mm in size, covering 2/3 of his right eyelid. Basal cell carcinoma was considered as a preliminary diagnosis and the Hughes procedure was performed. Histopathologically, a tumoral lesion with basaloid cell morphology was observed, located just under the atrophic epidermis, dermally located, well-circumscribed, not connected to the epidermis, nodular in nature, containing peripheral palisading and separations in some places, and monotonous in appearance. There were neoplastic mesenchymal cell foci resembling papillary mesenchymal bodies closely associated with epithelial cells. In the immunohistochemical study, BE-rep4 was positive and Bcl-2 and CD10 stromal cells were positive. The lesion was reported as “TBL (large nodular variant)”. No additional surgery was performed on the tumor.

Keywords: Trichoblastoma; eyelid; basal cell carcinoma

Trichoblastoma (TBL), first described by Headington in 1970, is considered a rare benign tumor arising from the follicular germ cell line.^{1,2} It most commonly occurs as papules or nodules in the head and neck area in adults aged 40-50. TBL is considered a benign mass and is very similar in appearance to basal cell carcinoma (BCC) and is often confused with it. Only 6 cases have been reported in the periocular region, and this rare mass should be kept in mind because it can develop malignant transformation and metastasis.³

CASE REPORT

An 81-year-old male patient had a lesion of approximately 25x10 mm in size, covering 2/3 of the right eyelid, with vascularity around it and a hemorrhagic crust in the middle (Figure 1, Figure 2). The patient had a complaint for 2 years. He had no additional diseases. Informed consent form was obtained from the patient. BCC was considered as a preliminary diagnosis, and a tarso-conjunctival flap and skin graft were taken from the upper lid (Hughes procedure)

TO CITE THIS ARTICLE:

Dertsiz Kozan B, Savar Çağlayan M, Bıçak T. Trichoblastoma on the eyelid: So what to do now?. Türkiye Klinikleri J Case Rep. 2025;33(3):106-9.

Correspondence: Betül DERTSİZ KOZAN

University of Health Sciences Faculty of Medicine, Diyarbakır Gazi Yaşargil Training and Research Hospital, Department of Eye Diseases Diyarbakır, Türkiye

E-mail: dr.dertsiz@hotmail.com



Peer review under responsibility of Türkiye Klinikleri Journal of Case Reports.

Received: 25 Feb 2025 **Accepted:** 21 Apr 2025 **Available online:** 11 Jul 2025

2147-9291 / Copyright © 2025 by Türkiye Klinikleri. This is an open access article under the CC BY-NC-ND license (<http://creativecommons.org/licenses/by-nc-nd/4.0/>).

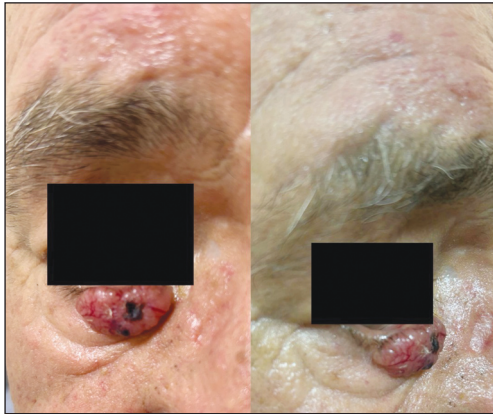

FIGURE 1: Preoperative appearance



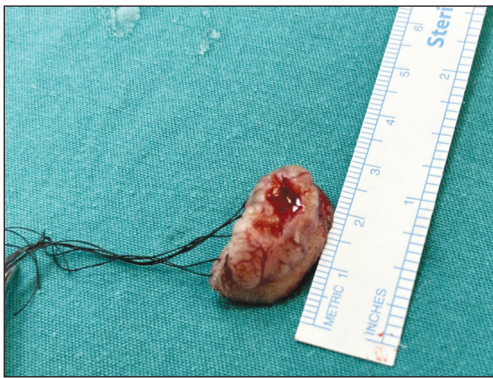

FIGURE 2: Excised view



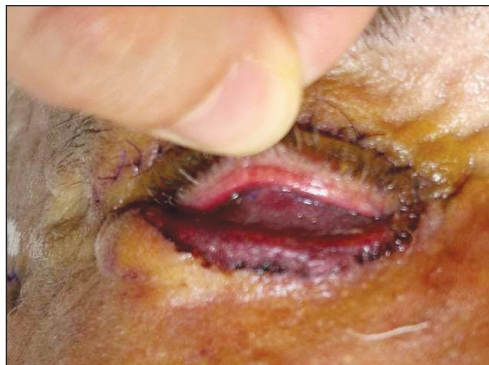

FIGURE 3: Hughes procedure

and a frost suture was placed on the lower lid (Figure 3). The frost suture was removed after 5 days. After 4 weeks, a tarso-conjunctival flap was cut from the lid gap to form the lower lid (Figure 4). At the 6th postoperative month, the patient's lower lid appeared cosmetically good. In the histopathological examination of the tumor, a tumoral lesion with basaloid cell morphology was observed, located just below the at-

rophic epidermis, dermally located, well-circumscribed, not connected to the epidermis, nodular in nature, with peripheral palisading and separations in some places, and monotonous appearance. Neoplastic mesenchymal cell foci resembling papillary mesenchymal bodies closely related to epithelial cells were noted in the tumor. No extension of the tumor into the subcutaneous fat tissue was observed (Figure 5). In the immunohistochemical study, BE-rep4 was positive and Bcl-2 and CD10 stromal cells were positive. The lesion was reported as "TBL (large nodular variant)". No additional surgery was performed on the tumor, whose pathological diagnosis was trichoblastoma.

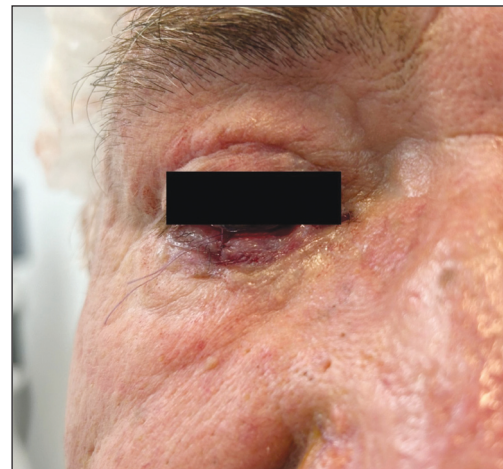

FIGURE 4: Appearance after flap excision

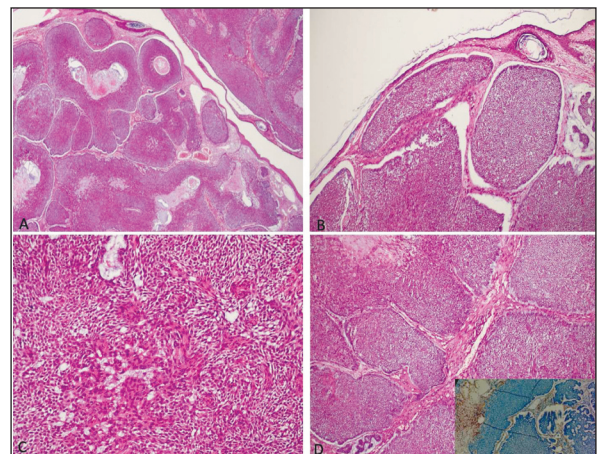

FIGURE 5: A, B) Dermal located basaloid tumoral lesion with no connection to the epidermis (H&E, x40 and H&E, x100), C) Monotonous tumor cells and papillary mesenchymal bodies associated with these cells (H&E, x200), D) Fibrotic stroma between tumor nodules, CD10 antibody positivity in the stroma (small figure)

DISCUSSION

TBL, trichoepithelioma and BCC are dermatological tumors of the follicular germ cell line. The term TBL has changed over time, and finally benign neoplasms of hair follicles took the term “trichogenic tumors”.^{4,5} Since the clinical and histological features of trichogenic tumors (rare, benign epithelial tumors) and BCC (the most common, malignant skin cancer) are similar, their diagnosis can be confusing.^{6,7} Making the correct diagnosis is very important and changes the treatment: BCC requires clean resection with free-edge surgical margins, whereas TBL requires simple surgical resection.⁸ In differential diagnosis: While there is many cytokeratin expressions in both tumors, it is important to detect CK8 and CK15 cytokeratin expression only in TBL.⁹ CD34 and CD10 positivity are other differential diagnoses.¹⁰ The presence or absence of androgen receptor expression in the tumor is another marker that can be used in differential diagnosis; In the study conducted by Izikson et al. it was determined that androgen receptor expression was seen in 78% of BCC but not in TBL.¹¹ Histologically trichoblastoma; It has a structure consisting of oval-shaped cells arranged in a palisadic manner, containing monomorphic cells that are symmetrical, separated from the environment by sharp boundaries, and show little mitotic activity. If BCC; It is a tumor that shows exophytic and endophytic growth, has an aggregation of pleomorphic basaloid cells, is in the form of an asymmetric nodule, shows excessive mitotic activity, and is accompanied by cell necrosis.¹²

In our case, the tumor was differentiated from BCC because it was unrelated to the epidermis, was dermally located, well-circumscribed, and had a nodular appearance, and no pleomorphism was observed in the tumor. In addition, in the immunohistochemical study, the fact that CD10 was positive in stromal cells and BCL2 was stained in stromal cells, not in tumoral cells, contrary to expectations in BCC, were also supportive for the diagnosis.¹³

Source of Finance

During this study, no financial or spiritual support was received neither from any pharmaceutical company that has a direct connection with the research subject, nor from a company that provides or produces medical instruments and materials which may negatively affect the evaluation process of this study.

Conflict of Interest

No conflicts of interest between the authors and / or family members of the scientific and medical committee members or members of the potential conflicts of interest, counseling, expertise, working conditions, share holding and similar situations in any firm.

Authorship Contributions

Idea/Concept: Betül Dertsiz Kozan, Mehtap Savar Çağlayan; **Design:** Betül Dertsiz Kozan; **Control/Supervision:** Tuğçem Bıçak; **Data Collection and/or Processing:** Betül Dertsiz Kozan; **Analysis and/or Interpretation:** Mehtap Savar Çağlayan; **Literature Review:** Betül Dertsiz Kozan, Tuğçem Bıçak; **Writing the Article:** Betül Dertsiz Kozan; **Critical Review:** Mehtap Savar Çağlayan, Tuğçem Bıçak; **References and Fundings:** Tuğçem Bıçak; **Materials:** Mehtap Savar Çağlayan.

REFERENCES

1. Headington JT. Tumors of the hair follicle. A review. *Am J Pathol.* 1976;85(2):479-514. [[PubMed](#)] [[PMC](#)]
2. Stanoszek LM, Wang GY, Harms PW. Histologic mimics of basal cell carcinoma. *Arch Pathol Lab Med.* 2017;141(11):1490-502. [[PubMed](#)]
3. Gounder P, Scantling-Birch Y, Caldwell C, Bassey-Duke D, Craig P, Madge SN. Periocular trichoblastoma: a diagnostic dilemma. *Case Rep Ophthalmol.* 2022;13(2):465-9. [[PubMed](#)] [[PMC](#)]
4. Suster S, Wong TY, Mihm MC. Tumors of the skin. In: Weidner N, Cote RJ, Suster S, Weiss LM, eds. *Modern Surgical Pathology*. 2nd ed. Philadelphia: WB Saunders; 2009. p.1890-945. [[Crossref](#)]
5. Wong TY, Reed JA, Suster S, Flynn SD, Mihm MC Jr. Benign trichogenic tumours: a report of two cases supporting a simplified nomenclature. *Histopathology.* 1993;22(6):575-80. [[Crossref](#)] [[PubMed](#)]
6. Demant M, Saltvig I, Trøstrup H, Schmidt VJ, Hesseløfeldt J. Don't judge a tumor by its biopsy! *Case Rep Dermatol.* 2020;12(3):266-74. [[PubMed](#)] [[PMC](#)]
7. Al Mushcab N, Husain R, Al Subaiei M, Al Qarni A, Abbas A, Al Duhileb M. Trichoblastoma mimicking basal cell carcinoma and the approach to its management: case report. *Int J Surg Case Rep.* 2021;86:106318. [[Crossref](#)] [[PubMed](#)] [[PMC](#)]
8. Vega Memije ME, Luna EM, de Almeida OP, Taylor AM, Cuevas González JC. Immunohistochemistry panel for differential diagnosis of Basal cell carcinoma and trichoblastoma. *Int J Trichology.* 2014;6(2):40-4. [[PubMed](#)] [[PMC](#)]
9. Kurzen H, Esposito L, Langbein L, Hartschuh W. Cytokeratins as markers of follicular differentiation: an immunohistochemical study of trichoblastoma and basal cell carcinoma. *Am J Dermatopathol.* 2001;23(6):501-9. [[Crossref](#)] [[PubMed](#)]
10. Subudhi P, Agarwal P, Patro S, Subudhi NR. Trichoblastoma of lid: a masquerading tumour. *BMJ Case Rep.* 2019;12(12):e232599. [[Crossref](#)] [[PubMed](#)] [[PMC](#)]
11. Izikson L, Bhan A, Zembowicz A. Androgen receptor expression helps to differentiate basal cell carcinoma from benign trichoblastic tumors. *Am J Dermatopathol.* 2005;27(2):91-5. [[Crossref](#)] [[PubMed](#)]
12. Yu DK, Joo YH, Cho KH. Trichoblastoma with apocrine and sebaceous differentiation. *Am J Dermatopathol.* 2005;27(1):6-8. [[PubMed](#)]
13. Patel P, Nawrocki S, Hinthner K, Khachemoune A. Trichoblastomas mimicking basal cell carcinoma: the importance of identification and differentiation. *Cureus.* 2020;12(5):e8272. [[PubMed](#)] [[PMC](#)]