DOI: 10.5336/ophthal.2023-100914

Clinical Outcomes of Patients with Combined Penetrating Keratoplasty and Pars Plana Vitrectomy Surgery Using Eckardt Temporary Keratoprosthesis: Retrospective Study

Eckardt Geçici Keratoprotez Kullanılarak Kombine Penetran Keratoplasti ve Pars Plana Vitrektomi Cerrahisi Uygulanan Hastaların Klinik Sonuçları: Retrospektif Çalışma

Şerife ÇİLOĞLU HAYAT^a,
Yusuf Cem YILMAZ^a,
Emre ALTINKURT^b,
Gizem SAYAR BİLGİN^c,
Zafer CEBECİ^b,
Nur KIR^b

^aBaşakşehir Çam and Sakura City Hospital, Clinic of Ophthalmology, İstanbul, Türkiye ^bİstanbul University İstanbul Faculty of Medicine, Department of Ophthalmology, İstanbul, Türkiye ^cBursa Yüksek İhtisas Training and Research Hospital, Clinic of Ophthalmology, Bursa, Türkiye

ABSTRACT Objective: To identify prognostic factors influencing the anatomical and functional outcomes of patients undergoing combined penetrating keratoplasty (PKP) and pars plana vitrectomy (PPV) with Eckardt temporary keratoprosthesis (TKP). Material and Methods: The study is a retrospective review of cases between 2015 and 2021 at the İstanbul University, Department of Ophthalmology, where combined PPV and PKP surgeries were performed using Eckardt TKP. Demographic data, etiologies, preoperative and postoperative ophthalmologic examination findings, as well as postoperative complications of the patients, were recorded. Corneal graft survival rates and preoperative factors that could affect survival, along with surgical methods, were analyzed. Results: In the study, 18 eyes were analyzed. The mean age of the cases was 42.4 years, and the average follow-up period was 26.9 months. Preoperatively, endophthalmitis was detected in 9 eyes (50%), retinal detachment in 8 eves (44.4%), and choroidal detachment in one eye (9%). The total corneal allograft survival rate was 22.2%. The mean survival time of the grafts was 12.2 months, showing a significantly decreased corneal graft survival rate in the presence of endophthalmitis (p=0.029). Conclusion: The use of temporary keratoprostheses can contribute to anatomical and functional success in patients undergoing combined PKP and PPV. It has been observed that the presence of intense inflammation, such as endophthalmitis, adversely affects corneal graft survival. It is crucial for patients to be carefully monitored for signs of corneal graft rejection and graft failure during postoperative follow-ups.

ÖZET Amac: Bu calismanin amacı, Eckardt geçici keratoprotezi (KP) ile kombine penetran keratoplasti (PKP) ve pars plana vitrektomi (PPV) yapılan hastaların, anatomik ve fonksiyonel sonuçlarını etkileyen prognostik faktörleri saptayabilmektir. Gereç ve Yöntemler: İstanbul Tıp Fakültesi Göz Hastalıkları Ana Bilim Dalında 2015-2021 yılları arasında Eckardt geçici KP kullanılarak, kombine PPV ve PKP cerrahisi yapılan vakaların dosyaları retrospektif olarak incelendi. Hastaların demografik bilgileri, etiyolojileri, ameliyat öncesi ve sonrası oftalmolojik muayene bulguları ile postoperatif komplikasyonları kaydedildi. Korneal greftlerin sağkalım oranları ve sağkalımı etkileyebilecek preoperatif faktörler ile cerrahi metodlar incelendi. Bulgular: Çalışmaya 18 göz dâhil edildi. Vakaların yaş ortalaması 42,4 yıl, takip süresi ortalaması ise 26,9 aydı. Gözlerin 9'unda (%50) endoftalmi, 8inde (%44,4) retina dekolmanı ve birinde (%9) koroidal dekolmanı saptandı. Total korneal allogreft sağkalım oranı %22,2 idi. Greft ortalama sağkalımı 12,2 aydı, endoftalmi varlığında korneal greftlerin sağkalım oranı önemli ölçüde azalmıştır (p=0,029). Sonuc: Geçici keratoprotez kullanımı, kombine PKP ve PPV'nin gerçekleştirildiği hastalarda anatomik ve fonksiyonel başarıyı sağlayabilmektedir. Endoftalmi gibi voğun inflamasyon varlığının, korneal greft sağkalımı olumsuz yönde etkilediği görülmüştür. Hastaların, postoperatif kontroller sırasında, kornea greft red belirtileri ve greft vetersizliği açısından, dikkatli takip edilmesi son derece önemlidir.

Keywords: Cornea transplantation; endophthalmitis; keratoplasty; vitrectomy Anahtar Kelimeler: Kornea nakli; endoftalmi; keratoplasti; vitrektomi

TO CITE THIS ARTICLE:

Çiloğlu Hayat Ş, Yılmaz YC, Altınkurt E, Sayar Bilgin G, Cebeci Z, Kır N. Clinical outcomes of patients with combined penetrating keratoplasty and pars plana vitrectomy surgery using eckardt temporary keratoprosthesis: Retrospective study. Turkiye Klinikleri J Ophthalmol. 2024;33(2):102-10.

Correspondence: Şerife ÇİLOĞLU HAYAT Başakşehir Çam and Sakura City Hospital, Clinic of Ophthalmology, İstanbul, Türkiye E-mail: serifeciloglu@gmail.com



Peer review under responsibility of Turkiye Klinikleri Journal of Ophthalmology.

Received: 22 Dec 2023

Received in revised form: 29 Jan 2024 Accepted: 02 Feb 2024

Available online: 12 Mar 2024

2146-9008 / Copyright © 2024 by Türkiye Klinikleri. This is an open access article under the CC BY-NC-ND license (http://creativecommons.org/licenses/by-nc-nd/4.0/). In cases involving both corneal and vitreoretinal pathologies, the need often arises for combined penetrating keratoplasty (PKP) and vitreoretinal surgery. While open-sky vitrectomy remains an option for anterior and posterior segment pathologies, it is not frequently the first choice due to the potential complications associated with hypotonia. Endoscopic pars plana vitrectomy (PPV) is a viable alternative, but not all medical centers have access to endoscopic surgical facilities. Another effective solution for maintaining globe integrity and facilitating retina visualization during PPV is the temporary keratoprosthesis (TKP).¹

The TKP acts as a bridge between anterior and posterior segment procedures and poses fewer risks than open-sky vitrectomy. It is typically inserted at the outset of surgery to facilitate posterior segment procedures, after which the TKP is removed, and PKP is performed. In today's medical field, there are various permanent keratoprostheses with different designs available. The fundamental concept of keratoprostheses was first introduced back in 1981 by Landers et al.² In 1987, Eckardt advanced the evolution by introducing his own design, featuring a wider optical zone and a shorter vertical length. This innovation resulted in an improved retinal view, even extending into the pars plana region.³ Building on Landers' pioneering work, a refined design emerged in 1993, known as the wide-field keratoprosthesis.⁴ Nowadays, there are many permanent keratoprosthesis with different designs. Boston Type 1 and 2, osteo-odonto KPro and AlphaCor are the most common forms.⁵

In the present day, the utilization of TKP in combined surgical procedures is on the rise. These situations demand prompt treatment to prevent vision loss and preserve ocular health. TKP serves as a valuable tool in addressing these conditions. In cases necessitating combined surgery, the primary objective is to minimize the occurrence of phthisis and enucleation, with the secondary goal being functional success. Prior studies have demonstrated variability in anatomical and functional outcomes. Significant disparities, particularly in terms of corneal graft survival, functional success, and complication rates, have been observed.⁶⁻⁸ As each patient and case is unique, treatment options should be tailored to the patient's specific condition. In light of these considerations, this study examines the clinical characteristics and outcomes of patients who underwent combined PKP and PPV with the use of the Eckardt TKP.

MATERIAL AND METHODS

In this study, we conducted a retrospective analysis of patient records from İstanbul University, Istanbul Faculty of Medicine, Department of Ophthalmology, from 2015 to 2021. The Institutional Ethics Committee of İstanbul University Faculty of Medicine approved the study protocol (November 5, 2021; no: 560557), and the study was conducted following the principles of the Declaration of Helsinki. Due to the retrospective design of the study, all patient information was de-identified and patient consent was not required.

Our study included patients with corneal pathology who required vitreoretinal surgery, specifically combined TKP, PPV, and PKP. We collected demographic information on the patients, their follow-up periods, preoperative and postoperative ophthalmological examination findings, as well as any postoperative complications. All patients were followed up for a minimum of 6 months.

Our primary outcome measures included the etiology of the initial pathologies, functional success, clarity of the corneal graft, and retinal attachment as indicators of anatomical success. For statistical analysis, we converted Snellen scale results to the logarithm of the minimum angle of resolution (LogMAR) scale. Hand motion and light perception were assigned values of 2.6 and 2.9 LogMAR, respectively. Functional success was defined as an improvement in best-corrected visual acuity (BCVA) compared to the baseline, while graft failure was defined as the development of corneal edema and an irreversible loss of corneal transparency.

Surgical procedures were conducted under general anesthesia by experienced surgeons, with TKP and PKP performed by E.A., and PPV performed by N.K/Z.C. In all cases, a 7.0 mm corneal button was removed using a trephine. We sutured a Ø 7 mm diameter, 2.8 mm depth Eckardt KP (Dutch Ophthalmic Research Center, D.O.R.C., Zuidland, the Netherlands) with 10/0 nylon sutures. Anterior segment procedures, such as intraocular lens (IOL) removal, pars plana lensectomy, scleral fixation IOL implantation, pupilloplasty, and synechiolysis, were performed as needed. Subsequently, vitrectomy trocars and an endoillumination probe were introduced through pars plana sclerotomies, and a standard 3port 23-G PPV surgery was performed. This included core vitrectomy, vitreous base cleaning, and fibrovascular membrane removal. Perfluorocarbon liquids were used to secure retinal attachment, and endolaser photocoagulation was applied. After examining the peripheral retina with scleral depression, the keratoprosthesis was removed, and a 7.5 mm corneal graft was sutured separately to the recipient bed using 10/0 nylon sutures. When necessary, perfluoropropane (C3F8), sulfur hexafluoride (SF6), or silicone oil was injected into the vitreous cavity.

STATISTICAL ANALYSIS

Statistical analysis was performed using the SPSS software version 22 (SPSS Inc., Chicago, IL, USA). The Shapiro-Wilk test was used to assess data distribution. Descriptive statistics were presented as mean \pm standard deviation. Categorical variables were expressed as numbers and percentages. Between-group comparisons were conducted using the Mann-Whitney test and Fisher's exact test. We estimated graft survival times with 95% confidence intervals using the Kaplan-Meier test. A significance level of p<0.05 was considered statistically significant.

RESULTS

A total of 18 eyes from 18 patients were included in this study. There were 11 (61.1%) male, and 7 (38.9%) female. The average age was 42.4 ± 13.6 years, and the mean follow-up period after the surgery was 26.9 ± 12.8 months. Five eyes were aphakic and 5 eyes were pseudophakic, at initial examination. Patient characteristics and outcomes are summarized in Table 1.

Regarding the etiology of the combined PKP and PPV surgery using Eckardt TKP, keratitis (33.3%) was the most common initiating factor, folTurkiye Klinikleri J Ophthalmol. 2024;33(2):102-10

lowed by open globe injuries (27.7%). When examining the diagnoses of vitreoretinal diseases, endophthalmitis was identified in nine eyes (50%), retinal detachment in eight eyes (44.4%), and the co-occurrence of choroidal detachment and retinal detachment in one eye (5.6%). All eyes exhibited significant corneal opacification, which hindered the adequate visualization of the posterior segment. The etiology of corneal opacification included bullous keratopathy in 6 eyes (33.3%), keratitis in 6 eyes (33.3%), traumatic scarring due to perforation in 5 eyes (27.8%), and one eye with corneal leukoma resulting from congenital cataract and multiple ocular surgeries (5.6%).

In addition to the TKP, PPV, and PKP operations, additional anterior segment reconstructions were necessary in 17 eyes, including peripheral anterior synechiolysis/extraction of membranes (8), pars plana lensectomy (6), IOL removal (5), peripheral iridectomy (3), pupilloplasty (1), hyphema washout (1), and scleral-fixated IOL implantation (2). Glaucoma was detected in 3 eyes at presentation (patient no 3, 10, and 14).

After combined surgery and the end of the follow-ups period, 16 eyes (88.9%) were aphakic, and 2 eyes (11.1%) were pseudophakic. Silicone oil was used as an endotamponade in 9 eyes (50%), C3F8 in 5 eyes (27.8%), and SF6 in one eye (5.6%). Among 16 aphakic patients, silicone oil was used in 7 cases (patient no 3, 6, 10, 12, 13, 16, and 18). All eyes had retinas that were successfully attached at the last follow-up. In cases where fundus examination was hindered by corneal pathology, we used ultrasonography to evaluate retinal attachment.

The initial mean BCVA was 2.8 ± 0.2 , while at the final examination, it was 2.4 ± 0.8 LogMAR, with a statistically significant difference (p=0.016). Functional success was observed in 7 eyes (38.8%) at the end of the follow-up.

The overall survival rate of corneal allografts was 22.2%. We investigated whether clinical and ocular features and surgical methods affected the transparency of corneal allografts or functional success during the postoperative period. Upon evaluating gender and corneal transparency, it was found that fe-

Complications Descentations Constraints Descentations Descentati	Patient No										
que duoi long const long constant const long constant long constant long lon	No			Etiology&	Preoperative	Preoperative			Postoperative	Preoperative	Postoperative
30 10 monatorellistication 1000 1 Construction 1000 1000 10 10 mergenetication 1000 1 1000 1000 1000 10 10 10 1000 1000 1000 1000 1000 1000 10 10 10 1000 1000 1000 1000 1000 1000 1000 10 10 1000 1000 1000 1000 1000 1000 1000 1000 10 10 1000 1000 1000 1000 1000 1000 1000 1000 10 10 1000 1000 1000 1000 1000 1000 1000 10 10 1000 1000 1000 1000 1000 1000 1000 10 10 1000 1000 1000 1000 1000 1000 1000 10 10 1000 1000 1000 1000 1000 1000 1000 10 1000 1000 1000 1000 1000 1000 1000 1000 10 1000 1000 1000 1000		Age	Gender	History	cornea	retina	Surgery*	Complications	cornea	BCVA	BCVA
interface interface <t< td=""><td>-</td><td>26</td><td>×</td><td>Previous congenital cataract surgery+</td><td>Leukoma</td><td>ш</td><td>Peripheric anterior synechiolysis+</td><td>Aphakia</td><td>Failure</td><td>LP</td><td>LP</td></t<>	-	26	×	Previous congenital cataract surgery+	Leukoma	ш	Peripheric anterior synechiolysis+	Aphakia	Failure	LP	LP
10 10 10 10 10 10 10 100				scleral fixated IOL implantation			IOL removal+C3F8 tamponade				
10 1 10 10 10 10 10 10 10 10 11 1 10 10 10 10 10 10 10 11 1 10 10 10 10 10 10 10 12 1 10 10 10 10 10 10 10 12 1 10 10 10 10 10 10 10 13 10 10 10 10 10 10 10 10 14 10 10 10 10 10 10 10 10 15 10 10 10 10 10 10 10 10 15 10 10 10 10 10 10 10 10 16 10 10 10 10 10 10 10 10 16 10 10 10 10 10 10 10 10 16 10 10 10 10 10 10 10 10 16 10 10 10 10 10 10 <t< td=""><td>2</td><td>41</td><td>Σ</td><td>Penetrating injury+IOFB</td><td>Scar</td><td>ш</td><td>Pars plana lensectomy+SF6 tamponade</td><td>Glaucoma, aphakia</td><td>Failure</td><td>MH</td><td>MH</td></t<>	2	41	Σ	Penetrating injury+IOFB	Scar	ш	Pars plana lensectomy+SF6 tamponade	Glaucoma, aphakia	Failure	MH	MH
0.1 1.1 Particulation (Particulation) Description (Particulatio	e	13	ш	Penetrating injury+glaucoma+aphakia	Scar	RD	Silicone oil tamponade	Aphakia	Clear	ГЪ	Ъ
1 Provide and interpretanging is a constrained and interpretanging is a constraine	4	57	ш	Herpetic keratitis+previous PKP+graft rejection	Bullous	RD	Silicone oil removal +synechiolysis +		Clear	MH	0.4
Outmont Outmont Outmont 1 Ferrometronic production of the produc							silicone oil tamponade+scleral fixated				
2 F Funded antificientemanginguistic Bolas Folde							IOL implantation				
Interfactore interfac	5	42	ш	Rheumatoid arthritis+penetrating injury+	Bullous	RD	Silicone oil removal+synechiolysis+C	Aphakia	Failure	MH	MH
OppOnt-sector manual geometry and the product of the produ				traumatic cataract+lensectomy+aphakiaprevious			3F8 tamponade				
61 M Perturbic injurvantaia Sat BQ Stanoal information Fault				RD (PPV)+scleral melting (scleral patch graft)							
43 F logoy of cipentie-provide Bulks Consoling Aprile Falle	9	56	Σ	Penetrating injury+aphakia	Scar	RD	Silicone oil tamponade+pupilloplasty	Aphakia	Failure	MH	MH
International constraints Constraints Constraints International constraints Enternational constraints Activational constraints Activational constraints International constraints International constraints International constraints Activational constraints Activational constraints International constraints	7	43	ш	History of idiopathic panuveitis+	Bullous	RD	Silicone oil removal+synechiolysis+	Aphakia	Failure	MH	MH
58 Monomental 68 Reading-Durating 78 Reading-Durating 78 Reading-Durating 78 No 78 Reading-Durating 78 No 78 No 78 No 79 No 70				RD (PPV, silicone oil, lens aspirastion)+			C3F8 tamponade				
68 10 Kettle Fetter <				ERM peeling+RD+aphakia							
3 No Reation Reaction and hole and concluments on the conclument of the conclume	80	58	Σ	Keratitis	Keratitis	ш	Silicone oil removal+ intravitreal vancomycin,	Aphakia	Failure	ГЪ	ГЪ
31 M Gentes Central conditionation Control conditionation Ear parameter False Ploate							ceftazidime and bevacizumab+ IOL removal				
51 M Hordy OL Globactering-Jacoma (Dod) Bloba Ch. D+R) Sice on elamporateri indectom+ Aprile Falue HI Sear Faster OL rippanetion Contral detachment (sprachronid flud drainge) Cu. D+R) Sice on elamporateri indectom+ Aprile Falue HI Sear Faster OL rippanetion Kentis Kentis Kentis Kentis Kentis Falue Falue Falue HI Solar detachment (sprachronid flud drainge) Kentis Kentis Kentis Kentis Falue	6	33	Σ	Keratitis	Keratitis	ш	Pars plana lensectomy	Glaucoma, aphakia	Failure	LP	MH
Seaf factor (Lingentation Octavolated (Lingentation) Social detectment (synchronidal diarge) Concial detectment (synchronidal diarge) Social detectment (synchronidal diarge) Explore (seatistic (PC)) Katalistic Social detectment (synchronidal diarge) Katalistic Honoy aphakistic Halo Social detectment (synchronidal diarge) Katalistic Katalistic Honoy aphakistic Halo Social detectment (synchronidal diarge) Katalistic Katalistic Katalistic Honoy aphakistic Halo Social detectment (synchronical diarge) Katalistic Katalistic Katalistic Honoy aphakistic Halo Lano Social diarge Katalistic Katalistic Katalistic Katalistic Honoy aphakistic Halo Lano Social diarge Katalistic Katalistic Katalistic Katalistic Halo Halo Lano <td>10</td> <td>51</td> <td>Σ</td> <td>History of IOL dislocation+glaucoma (Diod)</td> <td>Bullous</td> <td>Ch. D.+ RD</td> <td>Silicone oil tamponade+peripheral iridectomy+</td> <td>Aphakia</td> <td>Failure</td> <td>MH</td> <td>ΜH</td>	10	51	Σ	History of IOL dislocation+glaucoma (Diod)	Bullous	Ch. D.+ RD	Silicone oil tamponade+peripheral iridectomy+	Aphakia	Failure	MH	ΜH
70 Model detachment (spacehootide fluid detacements) 80 M set yo the predicate statis (PC) Keattis 81 Harty of herpetic statis (PC) Keattis 82 M Harty of herpetic statis (PC) Keattis 82 M Persistent comeal epithelial detect Persistent comeal epithelial detect Persistent comeal epithelial detect 82 M Persistent comeal epithelial detect Read Reschort/viction of temponade Aprila Reschort/viction of temponade Aprila Reschort/viction of temponade Persistent comeal epithelial detect 82 M Persistent comeal epithelial detect Read Reschort/viction of temponade Aprila Reschort/viction of temponade Aprila Reschort/viction of temponade Persistent comeal epithelial detect 82 M Read Reschort/viction of temponade Aprila Reschort/viction of temponade Aprila Reschort/viction of temponade Persistent comeal epithelial detect 81 M Read Reschort/viction of temponade Aprila Reschort/viction of temponade Aprila Reschort/viction of temponade Persistent comeal epithelial detect 82 M Read Reschort/viction of temponade Aprila Reschort/viction of temponade Aprila Reschort/viction of temponade Persistent comeal epithelial detect				Scleral fixated IOL implantation			IOL removal				
0 Not where the frequent (PC)+, for the frequent (PC)+,				Choridal detachment (suprachoroidal fluid drainage)	(
diadic retinopartivity diadic retinopartivity Persistent contractione Persistent contractione 25 M Peretrating injury-IOFB Scar E Persistent contractione April Failure Persistent contractione 20 M Peretrating injury-IOFB Scar E Persistent contractione April Failure Persistent contractione 21 M Vertistic contractione Keatitic E Persistent contractione April Failure Pice Pice 21 M Vertistic contractione Keatitic E Persistent contractione April Failure Pice Pice 21 M Vertistic contractione Reatitic contractione Reatitic contractione April Pice <td< td=""><td>11</td><td>50</td><td>Σ</td><td>History of herpetic keratitis (PKP)+</td><td>Keratitis</td><td>ш</td><td>Peripheric anterior synechiolysis/extruction of membranes+</td><td>Hipotony, aphakia</td><td>Failure</td><td>LP</td><td>HM</td></td<>	11	50	Σ	History of herpetic keratitis (PKP)+	Keratitis	ш	Peripheric anterior synechiolysis/extruction of membranes+	Hipotony, aphakia	Failure	LP	HM
25 M Perietation dietet April 4 Failue P 27 M Peretation july-IOFB Sart E Para plana hencetom-science of lamponade April 4 Failue P 28 M Rentition july-IOFB Sart E Para plana hencetom-science of lamponade April 4 Failue P 29 M Kentitis E Peretation plana hencetom-science of lamponade April 4 Failue P 21 F House PCP-glacoma Bulous R Peretation plana hencetom-science of lamponade April 4 P P 26 M Kentitis Kentitis E Para-science of lamponade April 4 P P P 27 M Kentitis Kentitis E P <td< td=""><td></td><td></td><td></td><td>diabetic retinopathy+VH</td><td></td><td></td><td>pars plana lensectomy+intravitreal vancomycin and ceftazidime</td><td>Ø</td><td></td><td></td><td></td></td<>				diabetic retinopathy+VH			pars plana lensectomy+intravitreal vancomycin and ceftazidime	Ø			
25 M Pentating injury-IOFB Car E Para laneactomy-silicone oi tamporade Aplakia Falue P 22 M Kertatis, contactens user Kertatis Kertatis Kertatis Aplakia Falue P 21 F Netoticiton contactens user Kertatis E Perpeticitantonade Aplakia Falue P 21 F History of previous PKP+glaucoma Bullous RD Perpeticitantonade Aplakia Falue P P 21 M Kertatis E Perpeticitantonade Aphakia Falue Cars P 26 M Pentating injury-sphakia+typhema+ Scar-corneal blod RD P <td< td=""><td></td><td></td><td></td><td>Persistent corneal epithelial defect</td><td></td><td></td><td></td><td></td><td></td><td></td><td></td></td<>				Persistent corneal epithelial defect							
22 N Keratitis, contact lens user Keratitis Ealure Falue Falue Para 1 A Ealure Ealure Ealure Ealure Ealure Para 51 F Histoy of previous PKP-faucona Bullous RC Peripheria infractomy Cerar	12	25	Σ	Penetrating injury+IOFB	Scar	ш	Pars plana lensectomy+silicone oil tamponade	Aphakia	Failure	ГЪ	ΜH
51 F Histoy of previous PKP+glaucoma Bulous RO Peripherai redectory 61 N Kentiss E Peripheric anterior synchrolysis+I/OL nerwork-C3F8 tamporade Aphakia Clear LP 76 M Penetrating injury-aphakia+typhema+ Scar-corneal blood RD Hyphema vashout-sG3F8 tamporade Aphakia Faiure LP 76 M Penetrating injury-aphakia+typhema+ Scar-corneal blood RD Hyphema vashout-sci0en of tamporade Aphakia Faiure LP 76 M Penetrating injury-aphakia+typhema+ Scar-corneal blood RD Hyphema vashout-sci0en of tamporade Aphakia Faiure LP 76 M Penetrating RD Hyphema vashout-sci0en of tamporade Clear Clear LP 77 Stating RD Penpenetratione of tamporade Clear Paine RD 78 F Penpenetratione of tamporade Clear Penpenetratione Paine RD 78 F Penpenetratione RD Penpenetratione of tamporade Clear HM Pine 78	13	22	Σ	Keratitis, contact lens user	Keratitis	ш	Pars plana lensectomy+silicone oil tamponade+	Aphakia	Failure	LP	ГЪ
51 F History of previous PKP-glaucoma Bullous RD Peripheric anterior synechiolysis+IOL neroval+C3FB tamponade Aphakia Clear LP 41 M Kentitis Kantitis E Pars plana tensectomy-C3FB tamponade Aphakia Failure LP 56 M Penetrating injury-aphakia+typhema+ Scar-corneal blood RD Hyphema washout-stiticone oil tamponade Aphakia Failure LP 56 F Pervious PKP-startfailure Bullous RD Perphericanterior oil tamponade Aphakia Failure LP 56 F Pervious PKP-startfailure Bullous RD Perphericanterion oil tamponade Clear Ma 0.1 56 F Pervious PKP-startfailure Bullous RD Perphericanterion oil tamponade Clear HM 0.1 51 F Pervious PKP-startfailure Bullous RD Periphericanterior synechiolysis/stituction of membranes Aphakia Clear HM 0.1 52 F Pervious PKP-startfailure Bullous RD Periphericanterior synechiolysis/struction of membranes Aphakia							peripheral iridectomy				
41 M Keratils E Para plana lensectomy-C3F8 tamponade Aphakia Faiure LP 56 M Penetrating injury-aphakia+typhema+ Scar+corneal blood RD Hyphema vashout-stilcone oil tamponade Aphakia Faiure LP 56 R Pervious PKP*graft faiuue Staining Staining Staining Staining Staining Faiure LP 56 F Pervious PKP*graft faiuue Bullous RD Perpheric anterior synctrolioyis+stilcone oil tamponade+ Clear HM 0.1 56 F Pervious PKP*graft faiuue Bullous RD Perpheric anterior synctrolioyis/stilcone oil tamponade+ Clear HM 0.1 56 F Pervious PKP*graft faiuue Bullous RD Perpheric anterior synctrolioyis/stilcone oil tamponade+ Clear HM 0.1 57 A Perpheric anterior synctrolioyis/stilcone oil tamponade+ Aphakia Faiure LP 58 F Pervious PKP*graft abscess K Perpheric anterior synctrolioyis/stilcone oil tamponade+ Aphakia Pine 59 F Perpheric anterior synctrolioyis/stilcone oil tamponade+ Aphakia Faiure LP	14	51	ш	History of previous PKP+glaucoma	Bullous	RD	Peripheric anterior synechiolysis+IOL removal+C3F8 tamponac	de Aphakia	Clear	LP	0.2
56 M Penetrating injury-aphakia+typhema+ Scar-toomeal blood RD Hyphema washout-stilcone oil tamponade Aphakia Faiure HM 66 F Previous PKP+graft faiure Bullous RD Penperici anterior syncholoyisis+silicone oil tamponade+ Clean HM 0.1 74 F Previous PKP+graft faiure Kraftis E Perperici anterior syncholoyisis/stilicone oil tamponade+ Clean HM 0.1 42 F Previous PKP+graft fabcees Kraftis E Perperici anterior syncholoyisis/struction of membranes+ Aphakia Faiure LP	15	41	Σ	Keratitis	Keratitis	ш	Pars plana lensectomy+C3F8 tamponade	Aphakia	Failure	LP	Ъ
corneal blood staining staining 56 F Previous PKP+graft failure Bullous RD Peripheric anterior synachiolysis+silicone oil tamponade+ Clear HM 0.1 56 F Previous PKP+graft failure Bullous RD Peripheric anterior synachiolysis+silicone oil tamponade+ Clear HM 0.1 42 F Previous PKP+graft abscess Kerattis E Peripheric anterior synachiolysis/skruction of membranes+ Aphakia Failure LP 10 Lemoval+silicone oil tamponade+peripheral indectomy Indectomy Indectomy Indectomy Indectomy	16	56	Σ	Penetrating injury+aphakia+hyphema+	Scar+corneal blood	RD	Hyphema washout+silicone oil tamponade	Aphakia	Failure	MH	MH
56 F Previous PKP+graft failure Bullous RD Peripheric anterior synecticloyisis+silicone oil tamponade+ Clear HM 0.1 1 Scleral fixede IOL implantation scleral fixede IOL implantation E Peripheric anterior synecticloyisis/struction of membranes+ Aphakia Failure LP 12 F Previous PKP+graft abscess Kerattis E Peripheric anterior synecticloyisis/struction of membranes+ Aphakia Failure LP 10 Lemoval+silicone oil tamponade+peripheral indectomy Indectomy Indectomy Indectomy				corneal blood staining	staining						
scleral fixated IOL implantation 42 F Previous PKP+graft abscess Keratitis E Peripheric anterior synechiolysis/extruction of membranes+ Aphakia Failure LP 10L removal+silicone oil tamponade+peripheral indectomy	17	56	ш	Previous PKP+graft failure	Bullous	RD	Peripheric anterior synechiolysis+silicone oil tamponade+	Clear	MH	0.1	
42 F Previous PKP+graft abscess Keratitis E Peripheric anterior synechiolysis/extruction of membranes+ Aphakia Failure LP IOL removal+silicone oil tamponade+peripheral indectomy							scleral fixated IOL implantation				
IOL removal+silicone oi tamponade+peripheral indectomy	18	42	ш	Previous PKP+graft abscess	Keratitis	ш	Peripheric anterior synechiolysis/extruction of membranes+	Aphakia	Failure	LP	MH
							IOL removal+silicone oil tamponade+peripheral iridectomy				

male gender was significantly associated with ongoing transparency (p=0.011). Age showed no statistically significant relationship or correlation with corneal transparency (p=0.134). Neither the presence of keratitis nor endophthalmitis at baseline, nor the usage of silicone oil and gas tamponade during surgery significantly affected corneal transparency at the end of the follow-up. However, aphakia was a significant influencing factor (p=0.245, p=0.082, p=1, p=0.569, p=0.039^{*}, respectively). Nevertheless, when comparing functional success with similar parameters in our series, no significant changes were observed (p>0.05, for all).

The mean graft survival time was 12.2 ± 1.8 months (Figure 1). Factors that might affect the survival of corneal allografts were examined (Table 2). The mean graft survival time was 8.1 ± 1 months with endophthalmitis and 16.3 ± 2.8 months without endophthalmitis (p=0.029) (Figure 2). The average graft survival time was 16.6 ± 3.3 months in women and

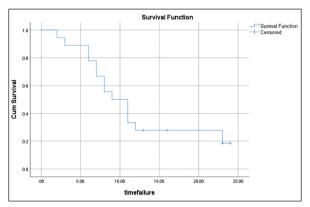

FIGURE 1: The Kaplan-Meier curves for overall corneal allograft survival. The mean graft survival time was 12.2±1.8 months.

 9.5 ± 1.6 months in men (p=0.041). The presence of keratitis or glaucoma at baseline, and the usage of silicone oil or gas tamponade were not significantly associated with corneal graft survival time (p=0.087, p=0.441, p=0.480, p=0.586, respectively). There was no significant difference between the presence of trauma etiology and mean corneal graft survival time (p=0.534). It was observed that additional anterior segment procedures performed in the same session or aphakia did not have a significant effect on the average graft survival time (p=0.215, p=0.055).

Secondary glaucoma was detected in two patients (patient no 2 and 9), postoperatively. It was noted that silicone oil was not the preferred treatment for patients with secondary glaucoma, and intraocular pressures were managed effectively with medical treatment. Postoperative secondary glaucoma did not significantly affect graft survival (p=0.718). Furthermore, one eye experienced hypotonia, and no eyes were enucleated during the follow-up period. Re-keratoplasty was recommended to 5 patients (patients number 2, 9, 12, 13, and 15) during follow-ups, but these patients declined the operation.

DISCUSSION

Performing vitreoretinal surgery in the presence of severe corneal pathologies presents a significant challenge. In such cases, it is beneficial to consider endoscopy-assisted PPV or the use of TKP for intraoperative retinal visualization.^{1,2,9} Endoscopy-assisted PPV offers shorter operation times but is limited by stereopsis deterioration and the inability to perform bimanual procedures.⁹ Conversely, using TKP prolongs the operation time but allows for more

TABLE 2: Factors affecting survival of corneal allografts.					
Factors	Graft survival time (months)	p value			
Absence/presence of keratitis	14.3±2.4/7.8±1.8	0.087			
Absence/presence of endophthalmitis	16.3±2.8/8.1±1	0.029*			
Absence/presence of initial glaucoma	11.3±1.8/16.3±7.7	0.441			
Silicone oil usage (-/+)	10.6±2.3/13.6±2.5	0.480			
Gas tamponade (-/+)	11.5±2.2/13.2±2.9	0.586			
Trauma (-/+)	13.1±2.3/9.2±1.8	0.534			
Absence/presence of peroperative additional anterior segment procedures	8.2±1.6/13.7±2.3	0.215			
Absence/presence of postoperative glaucoma	12.1±1.8/13±10	0.718			

*LogRANK test

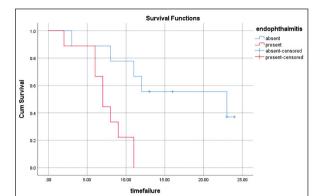

FIGURE 2: Comparison of Kaplan-Meier curves analyzing corneal allograft survival in the presence and absence of endophthalmitis.

The mean graft survival time was 8.1 ± 1 months with endophthalmitis and 16.3 ± 2.8 months without endophthalmitis (p=0.029).

flexibility during PPV, and it is preferred in cases of closed globe injuries, controlled intraocular pressure, and avoidance of hypotonia-related complications in combined surgical procedures.

In our series, all retinas (100%) remained attached postoperatively. This rate was consistent with the literature. We believe that the performance of retinal surgeries by an experienced surgical team is a contributing factor to this outcome. In the literature, postoperative retinal attachment rates have varied between 75% and 92%.^{6,7,10,11} We did not observe any need for a second vitreoretinal surgery due to retinal detachment, endophthalmitis, or proliferative vitreoretinopathy. In patients where fundus examination could not be conducted due to graft failure, retinal detachment was confirmed by USG. It should be noted that USG is a device and operator-dependent subjective method, and it may not be able to distinguish a retinal detachment localized in the periphery from a normal retinal tissue.

When corneal and vitreoretinal pathologies coexist, utilizing TKP facilitates vitrectomy. However, the functional outcomes are not as favorable as uncombined cases.^{6,12-14} The most significant challenge following this complex surgery, is the high risk of graft failure. In the literature, the incidence of corneal graft failure after combined procedures with a TKP ranges from 21% to 60%.^{1,6,14} The differences in graft failure rates can be attributed to the variability of ophthalmological findings among these patients, the nonuniform characteristics of the groups, and the diverse surgical procedures required for each patient.^{7,8}

In our study, corneal graft failure was observed in 14 eyes (77.8%), a rate higher than previous studies. Unlike prior research, we found an active infectious etiology in 50% of the cases in our cohort. The mean graft survival time was significantly shorter in eyes with endophthalmitis compared to those without it (p=0.029). Additionally, eyes with initial keratitis showed lower graft survival, although the difference was not statistically significant (p=0.087). Following any inflammation or corneal injuries, activated keratocytes were detected within the corneal stroma, leading to increased light scattering and contributing to the decline in corneal transparency.¹⁵ Previous studies utilizing in vivo confocal microscopy have confirmed the presence of elevated activated keratocytes in eyes diagnosed with endophthalmitis.^{16,17} In a study involving combined surgery for endophthalmitis and poor corneal clarity, 55.8% of eyes exhibited clear corneal grafts by the sixth month.¹⁸ Similarly, Lee et al. reported a high incidence of infectious pathologies and a low corneal graft survival rate (27.3%), mirroring our findings.¹⁹ Cabot et al. also established that eyes associated with infection had a significantly lower final corneal transparency rate.²⁰ Koçluk and Kasım mentioned that the presence of preoperative keratitis or endophthalmitis did not affect corneal graft survival time, although they identified a connection between anatomical insufficiency and preoperative endophthalmitis.¹⁰

In eyes with endophthalmitis, severe effects are observed on ocular tissues due to the inflammation caused by released endotoxins, exotoxins, enzymes, and microorganisms.²¹ Macdonald and colleagues demonstrated the migration of both epithelial and stromal cells in the recipient cornea toward the donor cornea through centripetal and vertical movements over time.²² Furthermore, recipient keratocytes and activated fibroblasts impact the donor stroma, leading to graft failure.²³ These changes serve as clear evidence of inflammation and heightened metabolic activation, which adversely affect the cornea in eyes with endophthalmitis. This inflammatory response also affects corneal Langerhans cells. Chronic inflammation in the cornea was evident in eyes with

Turkiye Klinikleri J Ophthalmol. 2024;33(2):102-10

endophthalmitis. Given the outcomes of our study and existing literature, we believe that active infection or inflammation may have influenced our postoperative functional success. Previous studies have demonstrated that performing keratoplasty in cases with active inflammation is a significant risk factor for graft failure.²⁴⁻²⁶ Therefore, it is imperative to inform patients about the potential risks of graft rejection and failure, especially in cases of active ocular inflammation.

Previous studies have suggested that endothelial cell loss may be more significant in aphakic eyes without a physical barrier between the anterior segment and vitreous.²⁷ In a similar way, Takkar et al. emphasized the role of the lens barrier in maintaining endothelial health. In vitrectomized eyes, aphakic patients were found to experience greater endothelial loss at each follow-up compared to phakic or pseudophakic eyes.²⁸ In a prospective study involving eyes that underwent vitrectomy and silicone oil injection, aphakic eyes exhibited significantly higher endothelial cell loss.²⁹ In our series, 88.9% of the eyes were aphakic after the combined procedure. We observed a significant correlation between postoperative corneal transparency and the absence of aphakia. In Mayalı et al. series, where silicone oil was used as tamponade in all patients, aphakia rates were lower (37.5%) compared to our series.⁸ The authors suggested that the lower aphakia rate may have a positive impact on preserving corneal transparency. In our study, aphakia influenced the overall graft survival rate: however, it was determined that it does not affect the corneal survival time. This can be elucidated by recognizing that aphakia exerts an escalating effect on the loss of corneal transparency, but it does not directly impact the timing of the development of graft failure. We believe that aphakia is a critical factor affecting corneal health and contributes significantly to the high corneal graft failure rates observed in our study.

Aphakic patients may require additional anterior segment manipulations, possibly leading to greater endothelial cell loss in the early postoperative period compared to phakic or pseudophakic patients. Corneal graft insufficiency may develop due to the loss of the anterior chamber barrier due to aphakia, damage to iris, the development of iris bombe, and synechiae at the anterior chamber angle. Iris tissue loss, which serves as a secondary barrier between the anterior and posterior segments, can amplify the effects of tamponade on the anterior segment. Takkar et al. demonstrated increased corneal endothelial cell loss due to anterior segment procedures performed during vitrectomy, both in the early and late postoperative periods.²⁸ Turbulence epitheliopathy may be another contributor to corneal endothelial cell loss.³⁰ In our series, anterior segment reconstructions were performed in 17 eyes during the surgery, which often involved extensive iris defects due to penetrating eye injuries or synechiolysis. We believe this to be another factor influencing corneal transparency in our study.

The impact of tamponade agents used in vitrectomized eyes on corneal endothelial health has been investigated in the literature, with varying results.^{19,28,31} Previous studies have suggested that using silicone oil in vitreoretinal surgery can stress corneal endothelial cells and lead to corneal decompensation over time.^{32,33} Takkar et al. and Lee et al., in their studies with different patient groups, showed that the usage of gas, air, or silicone oil tamponade did not make a significant difference, consistent with our results.^{19,28} We believe that further studies with larger, more homogeneous groups and longer follow-up periods are needed to explore the relationship between tamponade agents and corneal endothelial health in vitrectomized eyes.

During the follow-up period, secondary glaucoma was detected in two eyes (11.1%). This rate is consistent with the rates reported in the studies by Dong et al. and Nowomiejska et al.^{11,13} In patients with globe injuries, the risk of glaucoma increases due to factors such as trabecular meshwork deterioration, development of synechiae, angle blockage caused by bleeding, angle recession, or, in eyes accompanied by serious inflammation, blockage of the trabecular meshwork due to inflammatory cells and synechiae. Therefore, regular intraocular pressure monitoring during visits is crucial for these patient groups.

Phthisis bulbi and permanent hypotonia are other common complications following combined surg-

eries. In Roters et al. series, the rates of phthisis bulbi and persistent hypotony were 23.5% and 29%, respectively.¹⁴ In our study, hypotonia developed in one eye (5.5%) during the postoperative period. The low rate of hypotonia and the lack of necessity for evisceration or enucleation in our series may be attributed to the decision not to remove silicone oil in eyes where phthisis was anticipated, and there were no visual expectations. In additon, previous studies have found that a significant proportion of eyes have a decrease in BCVA compared to baseline, usually due to serious posterior segment pathologies such as endophthalmitis, glaucoma rupture, or advanced glaucoma.^{6,10,11,19} However, in our series, we observed that postoperative BCVA either remained stable or improved significantly and there were no eyes with decreased. We can say that the our visual results are compatible with the fact that there is no eye with phthis is or no need for evisceration or enucleation.

The main limitations of our study are its retrospective design and short follow-up period of some cases. Furthermore, the comparison and evaluation of results were challenging due to differences in patients' previous eye surgery history, disease etiology, and anatomical and functional discrepancies resulting from open globe injury and repair. Each patient had different levels of preoperative ocular involvement, making the predictive power of individual factors for functional success or corneal survival limited. Furthermore, the study exclusively focused on the results associated with the use of the Eckardt TKP, which prevented comparisons with other keratoprostheses. Therefore, the findings may not be generalized to other types of keratoprostheses.

CONCLUSION

In conclusion, combined PPV, TKP, and PKP surgery is a viable option for posterior segment pathologies when corneal pathologies obstruct visualization. Our results demonstrated that the mean graft survival time was significantly shorter in eyes with endophthalmitis, indicating the importance of considering active infectious etiology as a significant factor affecting corneal graft survival. We believe that highlighting these key points will better inform clinicians in patient monitoring. Even though our study may not have achieved a satisfactory level of functional success, it is worth noting that, the complexity and rarity of the surgery, and the severe ocular findings in these patients, the prevention of phthisis progression, the absence of enucleation requirements, and the preservation of initial vision in all patients can be considered significant achievements.

Source of Finance

During this study, no financial or spiritual support was received neither from any pharmaceutical company that has a direct connection with the research subject, nor from a company that provides or produces medical instruments and materials which may negatively affect the evaluation process of this study.

Conflict of Interest

No conflicts of interest between the authors and / or family members of the scientific and medical committee members or members of the potential conflicts of interest, counseling, expertise, working conditions, share holding and similar situations in any firm.

Authorship Contributions

Idea/Concept: Şerife Çiloğlu Hayat, Yusuf Cem Yılmaz, Emre Altınkurt, Gizem Sayar Bilgin, Zafer Cebeci, Nur Kır; Design: Şerife Çiloğlu Hayat, Yusuf Cem Yılmaz, Emre Altınkurt, Gizem Sayar Bilgin, Zafer Cebeci, Nur Kır; Control/Supervision: Serife Ciloğlu Hayat, Yusuf Cem Yılmaz, Gizem Sayar Bilgin, Zafer Cebeci, Nur Kır, Emre Altınkurt; Data Collection and/or Processing: Şerife Çiloğlu Hayat, Yusuf Cem Yılmaz, Gizem Sayar Bilgin, Emre Altınkurt, Zafer Cebeci, Nur Kır; Analysis and/or Interpretation: Şerife Çiloğlu Hayat, Yusuf Cem Yılmaz, Emre Altınkurt, Gizem Sayar Bilgin, Zafer Cebeci, Nur Kır; Literature Review: Şerife Çiloğlu Hayat, Yusuf Cem Yılmaz, Emre Altınkurt, Gizem Sayar Bilgin, Zafer Cebeci, Nur Kır; Writing the Article: Şerife Çiloğlu Hayat, Yusuf Cem Yılmaz, Emre Altınkurt, Zafer Cebeci, Nur Kır, Gizem Sayar Bilgin; Critical Review: Şerife Çiloğlu Hayat, Yusuf Cem Yılmaz, Emre Altınkurt, Zafer Cebeci, Nur Kır, Gizem Sayar Bilgin; References and Fundings: Şerife Ciloğlu Hayat, Yusuf Cem Yılmaz, Gizem Sayar Bilgin, Emre Altınkurt, Zafer Cebeci, Nur Kır; Materials: Şerife Çiloğlu Hayat, Yusuf Cem Yılmaz, Gizem Sayar Bilgin, Emre Altınkurt, Zafer Cebeci, Nur Kır.

REFERENCES

- Kapran Z, Ozkaya A, Erdogan G, Karakucuk Y, Gezginaslan TA, Perente I, et al. Wide-Field Landers Keratoprothesis in Various Combined Corneal and Vitreoretinal Problems: Twelve-Month Results. Ophthalmic Surg Lasers Imaging Retina. 2017;48(3):237-41. [Crossref] [PubMed]
- Landers MB 3rd, Foulks GN, Landers DM, Hickingbotham D, Hamilton RC. Temporary keratoprosthesis for use during pars plana vitrectomy. Am J Ophthalmol. 1981;91(5):615-9. [Crossref] [PubMed]
- Eckardt C. A new temporary keratoprosthesis for pars plana vitrectomy. Retina. 1987;7(1):34-7. [Crossref] [PubMed]
- Toth CA, Landers MB 3rd. A new wide-field temporary keratoprosthesis. Retina. 1993;13(4):353-5. [Crossref] [PubMed]
- Klufas MA, Yannuzzi NA, D'Amico DJ, Kiss S. Vitreoretinal aspects of permanent keratoprosthesis. Surv Ophthalmol. 2015;60(3):216-28. [Crossref] [PubMed]
- Khouri AS, Vaccaro A, Zarbin MA, Chu DS. Clinical results with the use of a temporary keratoprosthesis in combined penetrating keratoplasty and vitreoretinal surgery. Eur J Ophthalmol. 2010;20(5):885-91. [Crossref] [PubMed]
- Bové Álvarez M, Arumí CG, Distéfano L, Güell JL, Gris Ó, Mateo C, et al. Comparative study of penetrating keratoplasty and vitreoretinal surgery with Eckardt temporary keratoprosthesis in ocular trauma versus non-trauma patients. Graefes Arch Clin Exp Ophthalmol. 2019;257(11):2547-58. [Crossref] [PubMed]
- Mayalı H, Kayıkçıoğlu Ö, Altınışık M, Bıçak F, Kurt E. Clinical Results in Patients with Combined Penetrating Keratoplasty and Vitreoretinal Surgery Using Landers Wide-field Temporary Keratoprosthesis. Turk J Ophthalmol. 2019;49(5):270-6. [Crossref] [PubMed] [PMC]
- Gelender H, Vaiser A, Snyder WB, Fuller DG, Hutton WL. Temporary keratoprosthesis for combined penetrating keratoplasty, pars plana vitrectomy, and repair of retinal detachment. Ophthalmology. 1988;95(7):897-901. [Crossref] [PubMed]
- Koçluk Y, Kasım B. Clinical results of combined penetrating keratoplasty and vitreoretinal surgery. Arq Bras Oftalmol. 2022:S0004-27492022005007208. [Crossref] [PubMed]
- Nowomiejska K, Haszcz D, Forlini C, Forlini M, Moneta-Wielgos J, Maciejewski R, et al. Wide-Field Landers Temporary Keratoprosthesis in Severe Ocular Trauma: Functional and Anatomical Results after One Year. J Ophthalmol. 2015;2015:163675. [Crossref] [PubMed] [PMC]
- Garcia-Valenzuela E, Blair NP, Shapiro MJ, Gieser JP, Resnick KI, Solomon MJ, et al. Outcome of vitreoretinal surgery and penetrating keratoplasty using temporary keratoprosthesis. Retina. 1999;19(5):424-9. [Crossref] [PubMed]
- Dong X, Wang W, Xie L, Chiu AM. Long-term outcome of combined penetrating keratoplasty and vitreoretinal surgery using temporary keratoprosthesis. Eye (Lond). 2006;20(1):59-63. [Crossref] [PubMed]
- Roters S, Szurman P, Hermes S, Thumann G, Bartz-Schmidt KU, Kirchhof B. Outcome of combined penetrating keratoplasty with vitreoretinal surgery for management of severe ocular injuries. Retina. 2003;23(1):48-56. [Crossref] [PubMed]
- Bourne WM. Cellular changes in transplanted human corneas. Cornea. 2001;20(6):560-9. [Crossref] [PubMed]
- Fiore T, Torroni G, Iaccheri B, Cerquaglia A, Lupidi M, Giansanti F, et al. Confocal scanning laser microscopy in patients with postoperative endophthalmitis. Int Ophthalmol. 2019;39(5):1071-9. [Crossref] [PubMed]
- 17. Carpineto P, Agnifili L, Nubile M, Fasanella V, Doronzo E, Mastropasqua A, et al. Conjunctival and corneal findings in bleb-associated endophthalmitis: an

in vivo confocal microscopy study. Acta Ophthalmol. 2011;89(4):388-95. [Crossref] [PubMed]

- Dave A, Acharaya M, Agarwal M, Dave PA, Singh M, Mathur U. Outcomes of combined keratoplasty and pars plana vitrectomy for endophthalmitis with compromised corneal clarity. Clin Exp Ophthalmol. 2019;47(1):49-56. [Crossref] [PubMed]
- Lee DS, Heo JW, Choi HJ, Kim MK, Wee WR, Oh JY. Combined corneal allotransplantation and vitreoretinal surgery using an Eckardt temporary keratoprosthesis: analysis for factors determining corneal allograft survival. Clin Ophthalmol. 2014;8:449-54. [Crossref] [PubMed] [PMC]
- Cabot F, Redick DW, Pirakitikulr N, Quan AN, Giuffrida FP, Laura D, et al. Temporary keratoprosthesis combined vitreoretinal surgery and keratoplasty: visual and surgical outcomes. Journal of Clinical Ophthalmology. 2023;7(3):645-52. [Link]
- Kuhn F, Gini G. Vitrectomy for endophthalmitis. Ophthalmology. 2006;113(4):714. [Crossref] [PubMed]
- Macdonald EC, Gregory ME, Lockington D, Kennedy A, Roberts F, Ramaesh K. Observation of the in vivo movement of host keratocytes into donor tissue following corneal graft; a novel technique. Br J Ophthalmol. 2010;94(6):790-4. [Crossref] [PubMed]
- Hori J, Streilein JW. Dynamics of donor cell persistence and recipient cell replacement in orthotopic corneal allografts in mice. Invest Ophthalmol Vis Sci. 2001;42(8):1820-8. [PubMed]
- Williams KA, Roder D, Esterman A, Muehlberg SM, Coster DJ. Factors predictive of corneal graft survival. Report from the Australian Corneal Graft Registry. Ophthalmology. 1992;99(3):403-14. [Crossref] [PubMed]
- Tan DT, Janardhanan P, Zhou H, Chan YH, Htoon HM, Ang LP, et al. Penetrating keratoplasty in Asian eyes: the Singapore Corneal Transplant Study. Ophthalmology. 2008;115(6):975-82.e1. [Crossref] [PubMed]
- Williams KA, Esterman AJ, Bartlett C, Holland H, Hornsby NB, Coster DJ. How effective is penetrating corneal transplantation? Factors influencing longterm outcome in multivariate analysis. Transplantation. 2006;81(6):896-901. [Crossref] [PubMed]
- Friberg TR, Guibord NM. Corneal endothelial cell loss after multiple vitreoretinal procedures and the use of silicone oil. Ophthalmic Surg Lasers. 1999;30(7):528-34. [Crossref] [PubMed]
- Takkar B, Jain A, Azad S, Mahajan D, Gangwe BA, Azad R. Lens status as the single most important factor in endothelium protection after vitreous surgery: a prospective study. Cornea. 2014;33(10):1061-5. [Crossref] [PubMed]
- Goezinne F, Nuijts RM, Liem AT, Lundqvist IJ, Berendschot TJ, Cals DW, et al. Corneal endothelial cell density after vitrectomy with silicone oil for complex retinal detachments. Retina. 2014;34(2):228-36. [Crossref] [PubMed]
- Binkhorst CD. Corneal and retinal complications after cataract extraction. The mechanical aspect of endophthalmodonesis. Ophthalmology. 1980;87(7):609-17. [Crossref] [PubMed]
- Coman Cernat CC, Patoni Popescu SI, Maliţa D, Stanca S, Muşat O, Negru Ş, et al. Endothelial corneal cell damage after pars plana vitrectomy: analogy of different intraocular tamponade agents. Rom J Ophthalmol. 2021;65(2):141-9. [Crossref] [PubMed] [PMC]
- Tanaka M, Ando M, Kitagawa H, Shinohara I, Takebayashi H, Kiyokawa M, et al. Penetrating keratoplasty surgery combined with vitrectomy after failing previous corneal surgery. Retina. 2003;23(1):41-7. [Crossref] [PubMed]
- Noorily SW, Foulks GN, McCuen BW. Results of penetrating keratoplasty associated with silicone oil retinal tamponade. Ophthalmology. 1991;98(8):1186-9. [Crossref] [PubMed]