ORİJİNAL GÖRÜNTÜ ORIGINAL IMAGE

Fatih CANDAŞ,^a Akın YILDIZHAN,^a Zafer KÜÇÜKODACI,^b Rauf GÖRÜR,^a Haluk ŞAŞMAZ,^a Turgut ISITMANGİL^a

Services of ^aThoracic Surgery, ^bPathology, GATA Haydarpaşa Training Hospital, İstanbul

Geliş Tarihi/*Received:* 09.12.2015 Kabul Tarihi/*Accepted:* 03.02.2016

This case report was presented as a poster at 6th National Lung Cancer Congress, 8-11 May 2014, Antalya, Turkey.

Yazışma Adresi/*Correspondence:* Fatih CANDAŞ GATA Haydarpaşa Training Hospital, Service of Thoracic Surgery, İstanbul, TÜRKİYE/TURKEY fhcandas@yahoo.com

Key Words: Thoracic wall; adipose tissue, brown

Anahtar Kelimeler: Göğüs duvarı; yağ doku, kahverengi

Turkiye Klinikleri Arch Lung 2016;17(1):12

doi: 10.5336/archlung.2015-48926

Copyright © 2016 by Türkiye Klinikleri

A Rare Tumor of the Thoracic Wall: Hibernoma: Original Image

Nadir Bir Göğüs Duvarı Tümörü: Hibernoma

30-year-old man presented with a painless and soft mass which had been growing gradually for 2 years. The physical examination revealed a firm and mobile mass without any tenderness located in the left chest wall (Figure 1A). Computed tomography scan showed a 5x7x8 cm well-defined lobulated mass in the left infrascapular region, between fat and muscle attenuation (Figure 1B). Due to the heterogeneity of the lesion, a diagnosis of liposarcoma was initially considered but histologic examination of the ultrasound-guided needle biopsy of the lesion was revealed hibernoma. Hibernomas are rare, benign tumors of brown fat. The treatment comprises marginal excision, which is curative.¹ In our case, complete surgical excision was performed. Gross pathologic examination of the hibernoma demonstrated a well-vascularized, encapsulated, brown to yellow lobulated mass (Figure 1C). Histological examination showed lipid-containing tumor, mainly composed of multivacuolated cells (Figure 1D). At the 6-month follow-up, no recurrence was seen.

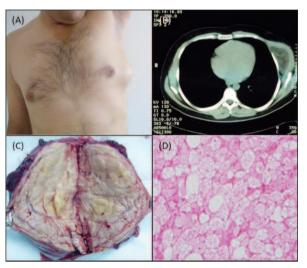

FIGURE 1: A) Firm and mobile mass without any tenderness located in the left chest wall. B) Thorax computed tomography showing a 5x7x8 cm well-defined lobulated mass in the left infrascapular region. C) Gross surgical specimen revealed an encapsulated, yellowbrown lobular mass. D) Microscopic image showing multi-vacuolated brown-fat cells with some scattered white adipocytes (HE, x200).

REFERENCE

1. Jaroszewski DE, Petris GD. Giant hibernoma of the thoracic pleura and chest wall. World J Clin Cases 2013;1(4):143-5.