OLGU SUNUMU CASE REPORT

DOI: 10.5336/anesthe.2022-90922

A Rare Syndrome After Intracranial Hemorrhage Operation: **Ogilvie Syndrome**

İntrakraniyal Kanama Operasyonu Sonrası Nadir Görülen Sendrom: Ogilvie Sendromu

Ozlem CANPOLATa, Melih Emre BACANAKa, Pınar KARABACAKa, Haci Ömer OSMANLIOĞLU^a, Dekize KIRDEMİR^a

This study was presented as an oral presentation at 21st National (International Participation) Intensive Care Congress, March 17-20, 2022, Antalya, Türkiye.

ABSTRACT Ogilvie syndrome (colonic pseudoobstruction); it is an acute and excessive dilatation of the colon with clinical and radiological colon obstruction, although there is no mechanical obstruction in the colon. In this syndrome, severe nausea-vomiting, abdominal pain and abdominal distension are seen as clinical findings. Although its etiology is not known exactly, it is assumed to occur due to autonomic nervous system dysfunction. This syndrome, which is seen especially after major trauma or operations, can cause an increase in morbidity and mortality; early diagnosis and treatment is very important in order to prevent important complications such as perforation and ischemia. In this case report, we aimed to present 2 patients who developed Ogilvie syndrome after postoperative neurosurgical surgery.

Keywords: Colonic pseudoobstruction; Ogilvie syndrome; intracranial hemorrhage

ÖZET Ogilvie sendromu (kolonik psödoobstrüksiyon); kolonda mekanik bir obstrüksiyon olmadığı hâlde klinik ve radyolojik olarak kolon obstrüksiyonu ile kolonun akut ve asırı derecede dilatasyonudur. Bu sendromda klinik bulgu olarak; ciddi bulantı-kusma, karın ağrısı ve abdominal distansiyon görülür. Etiyolojisi tam olarak bilinmemekle birlikte, otonom sinir sistemi disfonksiyonuna bağlı oluştuğu varsayılmaktadır. Özellikle majör travma veya operasyonlar sonrasında görülen; morbidite ve mortalitede artışa neden olabilen bu sendromun, perforasyon, iskemi gibi önemli komplikasyonlarını önleyebilmek için erken tanı ve tedavisi çok önemlidir. Bu olgu sunumunda, postoperatif nöroşirürjik cerrahi sonrası Ogilvie sendromu gelişen 2 hastayı sunmayı hedefledik.

Anahtar Kelimeler: Kolonik psödoobstrüksiyon; Ogilvie sendromu; intrakraniyal kanama

Ogilvie syndrome (colonic pseudoobstruction); is acute and excessive dilatation of the colon without mechanical obstruction. Its etiology is not fully known. Approximately 90% of patients have noncolon diseases such as metabolic or organic dysfunctions, postoperative or posttraumatic conditions.² While it is common after pelvic fractures and spine surgery, it can also be seen with hospitalization in the intensive care unit, infection and pharmacological agents used. Few cases have been reported after central nervous system pathologies or operations. It is thought to occur as a result of

Received: 27 Apr 2022

centrally affecting the autonomic nervous system.³ In this case report, we aimed to present 2 patients who developed Ogilvie syndrome while they were being followed up in the service after postoperative neurosurgical surgery at different times.

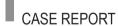

CASE 1

A 60-year-old female patient was transferred to the service after being followed up in the intensive care unit for 2 days after intracranial hematoma

Available online: 09 Jan 2023

Correspondence: Pinar KARABACAK

Department of Anesthesiology and Reanimation, Süleyman Demirel University Faculty of Medicine, Isparta, Türkiye E-mail: drpinara@gmail.com

Peer review under responsibility of Turkiye Klinikleri Journal of Anesthesiology Reanimation.

Accepted: 05 Jan 2023

Received in revised form: 18 Jul 2022

2146-894X / Copyright © 2023 by Türkiye Klinikleri. This is an open

access article under the CC BY-NC-ND license (http://creativecommons.org/licenses/by-nc-nd/4.0/).



^aDepartment of Anesthesiology and Reanimation, Süleyman Demirel University Faculty of Medicine, Isparta, Türkiye

evacuation. In her anamnesis, it was learned that she had hypothyroidism for 5 years, diabetes mellitus (DM) for 10 years and irregular medicament use. The patient, who could not be mobilized in the service follow-ups, developed abdominal distention, nauseavomiting complaints on the postoperative 5th day. The patient who did not have gas-stool output was evaluated by general surgery. In the computed tomography (CT) of the patient, who had acute abdomen on physical examination and no stool contamination on rectal examination, dilatation in the distal colon and air-fluid levels were observed (Figure 1). The patient, who did not have any pathology that would cause colon obstruction in the foreground, was taken to emergency operation. Ogilvie syndrome was considered because the patient who underwent intraoperative colonic decompression surgery had recently undergone major surgery, was old, had known DM, hypothyroidism, and did not have a mechanical pathology that could cause obstruction. Ogilvie syndrome was considered. The patient, whose postoperative treatment was performed in the intensive care unit, was extubated on the 1st postoperative day. The patient was transferred to the service for the completion of the treatment process after his vital signs were stable and his symptoms regressed in the intensive care followups. Informed consent was obtained from the patient's family.

CASE 2

A 72-year-old female patient was followed up in the service after ventriculoperitoneal shunt insertion. During this period, the patient was admitted to the intensive care unit due to the sudden development of unconsciousness in the patient who was hypertensive. In her anamnesis; it was learned that she had hypertension for 5 years and heart failure for 2 years. In the brain CT, bleeding was detected in the intraparenchymal area. She was operated by a neurosurgeon. The patient was admitted to the postoperative intensive care unit. During the followup, the patient who developed abdominal distension on the postoperative 4th day and had no stool output, showed distension in the colon and air-fluid levels in the abdominal CT (Figure 2). Ogilvie syndrome was diagnosed after other diagnoses that could cause obstruction were excluded. There was no abnormal finding in the laboratory results of the patient. The patient was administered 2 mg of neostigmine intravenously in approximately 5 minutes. The dose was repeated approximately 6 hours later. The patient was started on metoclopramide treatment prokinetic. The patient's symptoms regressed on the 3rd day of treatment. In the follow-ups, the patient was transferred to the service on the 7th day of her hospitalization. Informed consent was obtained from the patient's family.

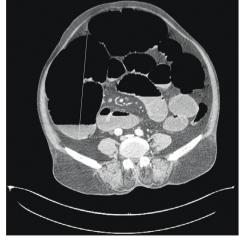

FIGURE 1: Case 1 dilated colon image in abdominal CT.
CT: Computed tomography.

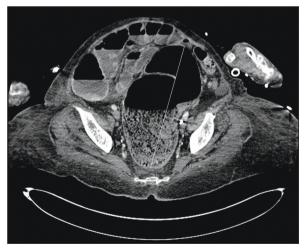

FIGURE 2: Case 1 dilated colon image in abdominal CT.
CT: Computed tomography.

DISCUSSION

Ogilvie syndrome was defined in 2 cases by Heneage Ogilvie in 1948, and is a syndrome characterized by acute and excessive distension of the colon, seen without mechanical obstruction.¹ Patients have nonspecific findings such as nausea, vomiting, abdominal pain and distention. The diagnosis was made after excluding acute abdomen-like clinical findings and other obstructive diagnoses in our patients. Abdomino-pelvic CT with intravenous contrast is the standard diagnostic test with 96% sensitivity and 93% specificity. It confirms colon dilatation and excludes mechanical obstruction.⁴ In our cases, the preliminary diagnosis was confirmed by CT after physical examination and clinical history (Figure 1).

Although its etiology and pathogenesis have not been explained, its incidence increases in metabolic dysfunctions, organic postoperative posttraumatic conditions.⁵ In fact, it is stated that this rate increases to 50-60% after surgical procedure or trauma.6 Ogilvie syndrome was observed in 2 of our patients after surgery. It is most commonly seen in patients in the 6th decade and mostly in men with additional diseases such as diabetes mellitus, failure, metabolic disorders, respiratory hyperparathyroidism, Parkinson's disease, heart failure and hypothyroidism.⁷ Our predisposing factors for Ogilvie syndrome are in case 1; had DM and hypothyroidism and case 2 had hypertension and heart failure. In both of our cases, advanced age, recent neurosurgical major surgeries were common predisposing factors. Contrary to expectations, 2 of our patients are women.

The most serious morbidity is the risk of colon perforation. Dilated colon with pneumoperitoneum, free peritoneal fluid or pneumatosis intestinal on CT leads to strong suspicion of perforation that requires urgent laparotomy. Its incidence has been reported to be approximately 15-20%, and the mortality risk after perforation is as high as 50%. The colon can tolerate dilution but the risk of perforation increases with the increase in the diameter of the colon. Although a margin greater than 9 cm is accepted for perforation in the literature, Vanek et al. accepted the

maximum tolerable cecum diameter of 12 cm because more than a quarter of patients beyond this limit were perforated.^{8,9} In our case, the diameter of the colon reached 21.3 cm at its widest point, and emergency decompression surgery was performed (Figure 2).

Several therapeutic approaches can be considered in Ogilvie syndrome: conservative treatment, pharmacological treatment and surgery. While the mortality of operated patients varies between 30-50%, the rate is between 14-30% in non-operated patients.⁴ Conservative treatment was successful in 70% of 1,027 cases examined by Wegener, but conservative treatment should not be continued for more than 3 days, since the risk of perforation increases in treatment exceeding 6 days.^{4,10,11}

Neostigmine, one of the pharmacological treatments, is a reversible cholinesterase inhibitor that reverses parasympathetic blockade and restores colonic motility. ^{12,13} Neostigmine was compared with placebo in 3 prospective randomized studies, and it was found to be statistically significantly more effective than placebo in all 3 studies (85-91% vs. 0%). ¹⁴⁻¹⁶ Neostigmine treatment was also applied in case 2.

In conclusion, Ogilvie syndrome is a very rare syndrome that is difficult to diagnose and can cause serious complications such as ischemia and perforation. Early diagnosis and appropriate treatment are important in terms of reducing mortality and morbidity.

Source of Finance

During this study, no financial or spiritual support was received neither from any pharmaceutical company that has a direct connection with the research subject, nor from a company that provides or produces medical instruments and materials which may negatively affect the evaluation process of this study.

Conflict of Interest

No conflicts of interest between the authors and / or family members of the scientific and medical committee members or members of the potential conflicts of interest, counseling, expertise, working conditions, share holding and similar situations in any firm.

Authorship Contributions

Idea/Concept: Özlem Canpolat, Pınar Karabacak; Design: Özlem Canpolat, Hacı Ömer Osmanlıoğlu; Control/Supervision:

Pakize Kırdemir, Pınar Karabacak; Data Collection and/or Processing: Özlem Canpolat, Melih Emre Bacanak; Analysis and/or Interpretation: Özlem Canpolat; Literature Review: Özlem Canpolat, Pınar Karabacak; Writing the Article: Özlem Can-

polat, Pınar Karacak; **Critical Review:** Pakize Kırdemir, Pınar Karabacak; **References and Fundings:** Hacı Ömer Osmanlıoğlu, Melih Emre Bacanak; **Materials:** Özlem Canpolat. Pınar Karacak.

REFERENCES

- Ogilvie H. Large-intestine colic due to sympathetic deprivation; a new clinical syndrome. Br Med J. 1948;2(4579):671-3. [Crossref] [PubMed] [PMC]
- Nanni G, Garbini A, Luchetti P, Nanni G, Ronconi P, Castagneto M. Ogilvie's syndrome (acute colonic pseudo-obstruction): review of the literature (October 1948 to March 1980) and report of four additional cases. Dis Colon Rectum. 1982;25(2):157-66. [Crossref] [PubMed]
- Wanklyn PD, German A. A case of refractory Ogilvie syndrome following a haemorrhagic stroke. Clin Med (Lond). 2013;13(6):623-4. [Crossref] [PubMed] [PMC]
- Pereira P, Djeudji F, Leduc P, Fanget F, Barth X. Ogilvie's syndromeacute colonic pseudo-obstruction. J Visc Surg. 2015;152(2):99-105. [Crossref] [PubMed]
- Baykan D, Öztürk G, Gezer M. Akut kolon obstrüksiyonlarında ogilvie sendromunun yeri [The place of ogylvies syndrome in the acute large bowel obstructions]. Van Tıp Derg. 2002;9(4):109-12. [Link]
- Tenofsky PL, Beamer L, Smith RS. Ogilvie syndrome as a postoperative complication. Arch Surg. 2000;135(6):682-6; discussion 686-7.
 [Crossref] [PubMed]
- Yazar FM, Kanat BH, Emir S, Bozan MB, Bilgiç Y, Şahin A, et al. An obstruction not to forget: pseudo-obstruction (Ogilvie syndrome): Single center experience. Indian J Crit Care Med. 2016;20(3):164-8. [Crossref] [PubMed] [PMC]
- Vanek VW, Al-Salti M. Acute pseudo-obstruction of the colon (Ogilvie's syndrome). An analysis of 400 cases. Dis Colon Rectum. 1986;29(3):203-10. [Crossref] [PubMed]
- Davis L, Lowman RM. An evaluation of cecal size in impending perforation of the cecum. Surg Gynecol Obstet. 1956;103(6):711-8. [PubMed]

- ASGE Standards of Practice Committee; Harrison ME, Anderson MA, Appalaneni V, Banerjee S, Ben-Menachem T, Cash BD, et al. The role of endoscopy in the management of patients with known and suspected colonic obstruction and pseudo-obstruction. Gastrointest Endosc. 2010;71(4):669-79. [Crossref] [PubMed]
- Wegener M, Börsch G. Acute colonic pseudo-obstruction (Ogilvie's syndrome). Presentation of 14 of our own cases and analysis of 1027 cases reported in the literature. Surg Endosc. 1987;1(3):169-74. [Crossref] [PubMed]
- Law NM, Bharucha AE, Undale AS, Zinsmeister AR. Cholinergic stimulation enhances colonic motor activity, transit, and sensation in humans. Am J Physiol Gastrointest Liver Physiol. 2001;281(5):G1228-37. [Cross-ref] [PubMed]
- De Giorgio R, Stanghellini V, Barbara G, Guerrini S, Lioce A, Vasina V, et al. Prokinetics in the treatment of acute intestinal pseudo-obstruction. IDrugs. 2004;7(2):160-5. [PubMed]
- Ponec RJ, Saunders MD, Kimmey MB. Neostigmine for the treatment of acute colonic pseudo-obstruction. N Engl J Med. 1999;341(3):137-41. [Crossref] [PubMed]
- Amaro R, Rogers Al. Neostigmine infusion: new standard of care for acute colonic pseudo-obstruction? Am J Gastroenterol. 2000;95(1):304-5. [Crossref] [PubMed]
- van der Spoel JI, Oudemans-van Straaten HM, Stoutenbeek CP, Bosman RJ, Zandstra DF. Neostigmine resolves critical illness-related colonic ileus in intensive care patients with multiple organ failure--a prospective, double-blind, placebo-controlled trial. Intensive Care Med. 2001;27(5):822-7. [Crossref] [PubMed]