Nergis EKMEN,^a Aysen HELVACI,^b Meral GÜNALDI,^c Naciye DEMİREL YILDIRIM,^b Hadi SASANİ^d

^aDepartment of Gastroenterology, İstanbul Bilim University Faculty of Medicine, ^bClinic of Haematology, Okmeydanı Training and Research Hospital, ^cClinic of Oncology, Bakırköy Dr. Sadi Konuk Training and Research Hospital, İstanbul ^dClinic of Radiology, Eğirdir Bone-Joint Diseases and Rehabilitation Hospital, Isparta

Geliş Tarihi/*Received:* 14.03.2015 Kabul Tarihi/*Accepted:* 13.12.2015

This was presented as a poster in 35th National Radiology Congress, 11-16 November 2014, Antalya, Turkey.

Yazışma Adresi/*Correspondence:* Hadi SASANİ Egirdir Bone-Joint Diseases and Rehabilitation Hospital, Clinic of Radiology, Isparta, TÜRKİYE/TURKEY hadi.sasani@gmail.com

doi: 10.5336/intermed.2015-44600

Copyright © 2016 by Türkiye Klinikleri

Primary Splenic Hemangioendothelioma: A Case Report and Literature Review

Primer Splenik Hemanjiyoendotelyom: Olgu Sunumu ve Literatürün Gözden Geçirilmesi

ABSTRACT Splenic tumors are rarely seen tumors. Primary non-lymphoid vascular tumors of spleen are hemangioma, lymphangioma, hamartoma, littoral cell angioma, hemangioendothelioma, myoid angioendothelioma and angiosarcoma. Primary splenic epithelioid hemangioendothelioma is very rare tumor among this group. Hemangioendothelioma is generally considered to have a potentially intermediate-borderline malignancy. In the literature review, among splenic hemangioendothelioma. Its frequency among splenic tumors is 0.3-14%. These tumors do not become in large sizes and have better prognosis. If they become large, they may cause symptoms such as pancy-topenia and hemolytic anemia due to splenomegaly and hypersplenism. Early diagnosis and treatment may prevent conditions such as widespread metastasis, splenic rupture and operative complications. In this article, we present clinical and imaging findings of epithelioid splenic hemangioendothelioma with review of other reported cases in the light of literature.

Key Words: Hemangioendothelioma; spleen; splenectomy; tomography, spiral computed; magnetic resonance imaging

ÖZET Dalak tümörleri nadir rastlanılan tümörlerdir. Dalağın primer non-lenfoid vasküler tümörleri hemanjiyom, lenfanjiyom, hamartom, littoral hücreli anjiyom, hemanjiyoendotelyom, miyoid anjiyoendotelyom ve anjiyosarkomdur. Primer splenik epitelioid hemanjiyoendotelyom, bu gruptaki en az görülen tümör türüdür. Genellikle hemajiyoendotelyomların, histopatolojik olarak ortasınır derecesinde habis potansiyele sahip olduğu düşünülmektedir. Literatürde splenik hemanjiyoendotelyom olguları arasında, çok az bir kısmının primer splenik epitelioid hemanjiyoendoteliyom olduğu bildirilmiştir. Splenik tümörler arasındaki sıklığı %0,3-14'tür. Bu tümörler büyük boyutlara ulaşmazlar ve prognozları oldukça iyidir. Eğer büyürler ise hipersplenizm ve splenomegaliye bağlı hemolitik anemi ve pansitopeni gibi semptomlara sebep olabilirler. Erken tanı ve tedavi ile metastatik yayılım, dalak rüptürü ve cerrahi komplikasyonlar önlenebilir. Bu yazıda, epitelioid splenik hemanjiyoendoteliyom olgusunun klinik ve görüntüleme bulguları sunulmuş olup literatür gözden geçirilerek tartışılmıştır.

Anahtar Kelimeler: Hemanjiyoendotelyom; dalak; splenektomi; tomografi, spiral bilgisayarlı; manyetik rezonans görüntüleme

Turkiye Klinikleri J Intern Med 2016;1(1):51-4

plenic tumors are more rarely seen comparing to other visceral organ tumors. Primary tumors of spleen are divided into non-lymphoid and lymphoid groups. Vascular neoplasms of non-lymphoid tumors consist the vast majority part.¹

Hemangioma is the most common seen nonlymphoid vascular tumor of spleen and has benign characteristic. Its frequency among splenic tumors is 0.3-14%.² These tumors do not become in large sizes and have better prognosis. If they become large, they may cause symptoms such as pancytopenia and hemolytic anemia due to splenomegaly and hypersplenism.² Hemangiosarcoma is very rare non-lymphoid primary malign neoplasm of spleen.² Hemangiosarcomas which may be in larger dimensions, are able to have very aggressive and fatal characteristic. Life expectancy of patients with hemangiosarcoma is less than one year.³ Widespread metastasis and catastrophic outcomes such as splenic rupture is possible. Among primary vascular tumors, epithelioid hemangioendotheliomas (HE) are rare intermediate vascular tumors.² These tumors never perform the exact biological behavior.⁴ They may be seen just like hemangioma or hemangiosarcoma.5

CASE REPORT

A 42-year-old male patient admitted to our clinic with complaint of left-side abdominal pain. His physical examination and all laboratory (biochemical tests, complete blood count) findings were found as normal. In abdominal ultrasonography examination, splenomegaly with multiple lesions (the largest size of 38x36 mm) in hypo-echoic appearance were observed (Figure 1). Blood flow velocities, flow patterns and directions were normal in Doppler ultrasonography. Abdominal computed tomography (CT) revealed multiple hyperdense nodular lesions in the splenic parenchyma (Figure 2). Characteristics of lesions were not compatible with metastasis in abdominal magnetic resonance imaging (MRI) (Figure 3). No imaging finding in the favor of metastasis was detected in thoracoabdominal CT study. Regarding to these findings, splenectomy was performed subsequently. In the pathological examination, many foci of HE were reported (Figure 4). Mild nuclear polymorphism, mitosis 1/50 (High Power Field-HPF), no necrosis, Ki 67 proliferation index less than 5% were observed in pathological examination. CD3, CD4 and factor 8 staining were positive. S-100, CD68, CD8, cytokeratin staining and immune reactivity were negative. After 2-year post-operation follow up, all of physical examination, laboratory and imaging findings were remaining stable.

DISCUSSION

HE is considered as an intermediate-borderline characterized malignancy.⁶ Generally, it can be seen in some regions including soft tissues, extremities, retroperitoneum, bones, liver, lung, brain, meninx, lymph nodes and skin.⁷ However, splenic involvement of HE is rarely seen condi-

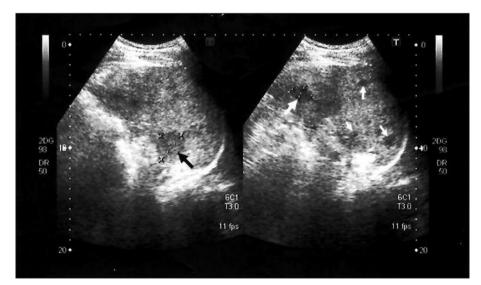

FIGURE 1: Abdominal Ultrasonography shows multiple hypoechoic lesions in the spleen (arrows).

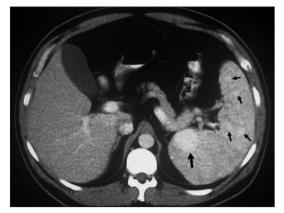

FIGURE 2: Abdominal CT study in late veneous phase shows multiple fullenhanced nodular lesion (black arrows) in splenic parenchyma.

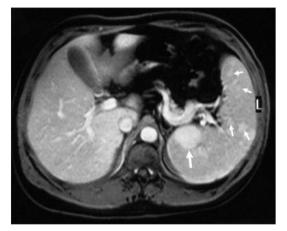

FIGURE 3: Abdominal MRI examination depicts multiple full-enhanced nodular lesion (White arrows) in late veneous phase.

tion.¹ In the current study, a literature review of splenic HE was conducted following a search of PubMed using the key words hemangioendothelioma and spleen or splenic hemangioendothelioma. Including seven cases in total, five of them were adults and two were in the pediatric age group. Non-specific symptoms such as weakness or abdominal swelling can be seen in patients with HE. In addition to these findings, palpable mass, hematologic abnormalities, hypo-hypersplenism, normochromic-normocytic anemia, trauma related consumption coagulopathy splenic rupture organ metastases and splenic rupture have been reported.^{1,2,7-10}

In the literature, Kaw et al. reported a case of 48-year-old male patient who had been examined for chronic anemia and later, HE detected in the

spleen. It was reported that the anemia was recovered during the follow up after the splenectomy.² Another case of 58-year-old female patient who admitted with abdominal pain. In this case HE was detected after splenectomy.¹ Fuchs et al. reported a 78-year-old female patient with splenomegaly, HE diagnosed after splenectomy for the risk of splenic rupture. No metastasis had been detected, however 6 months after splenectomy, the patient died.¹¹ In another case, splenic HE was diagnosed in a newborn infant who had segmental splenectomy due to hypovolemic shock which had been caused by spontaneous rupture of the spleen; a year later, splenic functions were totally normal.¹² By now, only two pediatric cases have been reported in literature; the first case was a 9-year-old male with HE of the liver and spleen who had received a partial splenectomy, however, he succumbed to consumptive coagulopathy.⁹ The second one, was the case of a 9-year-old female patient with splenic HE, who underwent a partial splenectomy. The patient showed no recurrence or complications during the 15-month follow up.¹³ In our case, the only presented symptom was left-side abdominal pain. Hematological parameters were completely normal. After the splenectomy, the patient was fol-

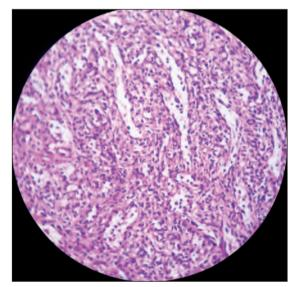

FIGURE 4: Histopathologic examination: 400x view reveals multiple epithelioid hemangioendothelioma foci and the pale-staining cuboidal endothelial cells.

(See color figure at

http://www.turkiyeklinikleri.com/journal/ic-hastaliklari-dergisi/500/tr-index.html)

lowed up to 2 years revealed normal laboratory and physical examinations findings.

However definitive diagnosis cannot always be made by imaging. In general, radiological imaging in primary vascular tumors of spleen is not specific. In abdominal CT, the vascular composition of neoplasm can only be evaluated when the contrast material is given.¹⁴ It was very difficult to diagnose HE in our patient, because the images of US, MRI and CT were nonspecific for diagnosis as well as for metastasis. The patient was operated due to multiple lesions in the spleen and only after the pathological study, splenic epithelioid HE was diagnosed. Eventhough, HE is the rarest tumor among non-lymphoid vascular splenic tumors; its clinical course is variable from benign hemangioma to malign hemangiosarcoma. Despite it is an intermediate-borderline tumor, rupture related to the growth of tumor or the possibility of metastasis can make this tumor as in malign characteristic. Excision of the mass before developing to be in the larger sizes, provides it to have good outcome results. Because early diagnosis and treatment may prevent conditions such as widespread metastasis, splenic rupture and operative complications. We strongly emphasize its clinical consideration and importance in differential diagnosis.

- Ferrozzi F, Bova D, De Chiara F. Hemangioendothelioma of the spleen: imaging findings at color Doppler, US, and CT. Clin Imaging 1999;23(2):111-4.
- Kaw YT, Duwaji MS, Knisley RE, Esparza AR. Hemangioendothelioma of the spleen. Arch Pathol Lab Med 1992;116(10):1079-82.
- Wolf BC, Neiman RS. Disorder of the spleen. In: Bennington JL, ed. Major Problems in Pathology. 2nd ed. Philadelphia, Pa: WB Saunders Co; 1989. p.192-204.
- Abbott RM, Levy AD, Aquilera NS, Grospe L, Thompson WM. From the archives of the AFIP: primary vascular neoplasms of the spleen-radiologic pathologic correlation. Radiographics 2004;24(4):1137-63.
- Van Beers B, Roche A, Mathie D, Menu Y, Delos M, Otte JB, et al. Epithelioid hemangioendothelioma of the liver: MR and CT findings. J Comput Assist Tomogr 1992;16(3):420-4.

REFERENCES

- Nayler SJ, Rubin BP, Calonje E, Chan JK, Fletcher CD. Composite hemangioendothelioma: a complex, low grade vascular lesion mimicking angiosarcoma. Am J Surg Pathol 2000;24(3):352-61.
- Bollinger BK, Laskin WB, Knight CB. Epitheliod hemangioendothelioma with multiple site involvement. Literature review and observations. Cancer 1994;73(3):610-5.
- Tiu CM, Chou YH, Wang HT, Chang T. Epithelioid hemangioendothelioma with intrasplenic metastases: ultrasound and computed tomography appearance. Comput Med Imag Graph 1992;16(4):287-90.
- Goyal BA, Babu SN, Kim V, Katariya S, Rao KL. Hemangioendothelioma of liver and spleen: trauma-induced consumptive coaguluopathy. J Pediatr Surg 2002;37(10): E29.
- 10. Cherniave AL, Mikhaleva LM. [Malignant

splenic hemangioendothelioma]. Arkh Patol 1997;59(6):56-9.

- Fuchs M, Fuchs G, Schleff J. [Malignant hemangioendothelioma of the spleen as an incidental finding of abdominal surgery]. Chirurg 1990;61(2):134-6.
- Cerda J, Lugue Mialdea R, Soleto J, Martín-Crespo R, Aguilar F. Segmentary splenectomy of the lower tip because of spontaneous rupture of a splenic hemangioendothelioma in a new--born child a case report. Eur J Pediatr Surg 1994;4(2):113-5.
- Wang Z, Zhang L, Zhang B, Mu D, Cui K, Li S. Hemangioendothelioma arising from the spleen: a case report and literature review. Oncol Lett 2015;9(1):209-12.
- Ferrozzi F, Bova D, Draghi F, Garlaschi G. CT findings in primary vascular tumors of the spleen. AJR Am J Roentgenol 1996;166(5): 1097-101.