Symptomatic Failure in Endovenous Thermal Ablation Caused by the Existence of Type-B Saphenopopliteal Junction: Original Image

Endovenöz Termal Ablasyonda Tip-B Safenopopliteal Bileşke Varlığının Neden Olduğu Semptomatik Başarısızlık

Indovenous thermal ablations (laser or radiofrequency), are the current treatment modalities of the incompetent superficial veins of the lower extremity. The indications of these procedures are identical to those of the sclerotherapy and open surgery.¹ Axial veins, namely the great saphenous vein (GSV), small saphenous vein (SSV), and the accessory saphenous veins (ASVs) are the primary targets of this therapy. However, anatomic variations in the venous system are numerous, and they all re-

quire different strategies according to their diversity for the proper treatment. As the knowledge about the venous system is steadily increasing with the use of ultrasonography, clinical vascular anatomy is now in a period of detailed reconsideration.² In this paper, an uncommon anatomic variation of the Saphenopopliteal Junction (SPJ) (Type-B) with the cranial continuation of the insufficient SSV and its endovenous treatment that complemented the previous ablation of the GSV was reported.

A 42-year-old female referred to our outpatient clinic with the persistent symptoms of venous insufficiency despite she had been treated with the endovenous thermal ablation three months ago. She was complaining about the ineffectiveness of the procedure she had been applied. She had been treated with endovenous laser ab-

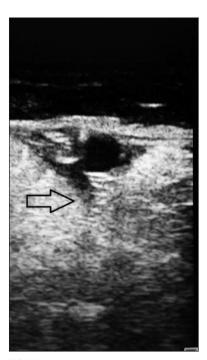

FIGURE 1: Arrow is indicating the type-B saphenopopliteal junction. Partial endothelial changes due to the previous incomplete ablation are seen inside the small saphenous vein.

Hamit Serdar BAŞBUĞ,^a Hakan GÖÇER,^a Yalçın GÜNERHAN,^a Kanat ÖZIŞIK^a

^aDepartment of Cardiovascular Surgery, Kafkas University Faculty of Medicine, Kars

Geliş Tarihi/*Received:* 27.12.2015 Kabul Tarihi/*Accepted:* 22.01.2016

This case was presented as a poster at 17th Congress of Vascular and Endovascular Surgery, 29 October-1 November 2015, Antalya, Turkey.

Yazışma Adresi/Correspondence: Hamit Serdar BAŞBUĞ Department of Cardiovascular Surgery, Kafkas University Faculty of Medicine, Kars, TÜRKİYE/TURKEY s basbug@hotmail.com

Key Words: Saphenous vein; venous insufficiency; endovascular procedures.

Anahtar Kelimeler: Safenöz ven; venöz yetmezlik; endovasküler prosedürler

Turkiye Klinikleri J Cardiovasc Sci 2016;28(1):43-4

doi: 10.5336/cardiosci.2015-49349

Copyright $\ensuremath{\mathbb{C}}$ 2016 by Türkiye Klinikleri

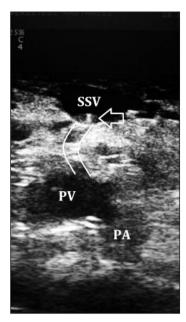

FIGURE 2: Transverse view of the saphenopopliteal junction (SFJ) at the level popliteal fossa. The arrow is showing the radiofrequency ablation catheter. The parabolic lines are showing the Type-B SFJ. Note the diameter of the small saphenous vein above the level of SFJ that should normally be smaller. SSV: Small saphenous vein; PV: Popliteal vein; PA: Popliteal artery.

lation to her SSV in a vascular surgery clinic. Color Doppler ultrasound examination revealed a persistent insufficiency in the SSV and the presence of an anatomical variation of SPJ (Figure 1). She had a type-B SPJ and the SSV having endothelial signs of previous incomplete endovascular thermal ablation (Figure 2). It was thought that the endovenous ablation had probably been done until the SPJ, and the cranial extension of the SSV had been ignored and left untreated. We performed an additional endovenous radiofrequency ablation again to the SSV to complete the treatment. SSV was accessed at the mid-calf level that is the divergence point from the sural nerve. The RF catheter was advanced until it can no further be progressed anymore (Figure 3). SSV was ablated from this segment backwards. After the procedure, the leg was wrapped with a compression bandage and kept elevated for six hours. The patient was discharged on the same day and advised to rest for the next two days.

In contrary to the GSV, which has less anatomic variations, the anatomy of the SSV demonstrates significant variability concerning the connection with the popliteal vein (PV).³ Therefore, a classification system for the saphen opopliteal junction (SPJ) was established by the International Union of Phlebology (IUP). This system concentrates on the type of the junction (SPJ) and its interaction with the cranial (thigh) extension rather than the junctional (SPJ) level.⁴ Type-B SPJ is a rare variation and seen only in 15.1% of the studied population.³

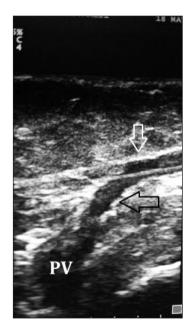

FIGURE 3: The white arrow is showing the small saphenous vein and the radiofrequency ablation catheter inside the SSV. The black arrow is showing the Type-B saphenopopliteal junction. PV: Popliteal vein.

 Özçalışkan Ö, Arslanoğlu Y, Deniz H, Gökaslan G, Güzel G, Yasım A, et al. [Early and mid term results of our 120 patients treated with endovenous ablation techniques in terms of deep venous thrombosis and clinical improvement]. Damar Cer Derg 2012;21(3):263-8.

REFERENCES

- Oğuzkurt L. Ultrasonographic anatomy of the lower extremity superficial veins. Diagn Interv Radiol 2012;18(4):423-30.
- Schweighofer G, Mühlberger D, Brenner E. The anatomy of the small saphenous vein: fascial and neural relations, saphenofemoral junction, and valves. J Vasc Surg 2010;51(4):982-9.
- Cavezzi A, Labropoulos N, Partsch H, Ricci S, Caggiati A, Myers K, et al. Duplex ultrasound investigation of the veins in chronic venous disease of the lower limbs--UIP consensus document. Part II. Anatomy. Eur J Vasc Endovasc Surg 2006;31(3):288-99.